AD	

Award Number: DAMD17-97-C-7057

TITLE: Low-Level Sarin Neurotoxicity and its Modulation by Pyridostigmine

PRINCIPAL INVESTIGATOR: Barry W. Wilson, Ph.D.

CONTRACTING ORGANIZATION: University of California Davis, California 95616

REPORT DATE: October 2001

TYPE OF REPORT: Annual

PREPARED FOR: U.S. Army Medical Research and Materiel Command Fort Detrick, Maryland 21702-5012

DISTRIBUTION STATEMENT: Approved for Public Release; Distribution Unlimited

The views, opinions and/or findings contained in this report are those of the author(s) and should not be construed as an official Department of the Army position, policy or decision unless so designated by other documentation.

20020225 073

# REPORT DOCUMENTATION PAGE

Form Approved OMB No. 074-0188

Public reporting burden for this collection of information is estimated to average 1 hour per response, including the time for reviewing instructions, searching existing data sources, gathering and maintaining the data needed, and completing and reviewing this collection of information. Send comments regarding this burden estimate or any other aspect of this collection of information, including suggestions for reducing this burden to Washington Headquarters Services, Directorated for Information Operations and Reports, 1215 Jefferson Davis Highway, Suite 1204, Arlington, VA 22202-4302, and to the Office of Management and Budget. Reservery Reduction Project (0704-0188) Washington, DC 20503

1. AGENCY USE ONLY (Lasve   2. REPORT DATE   3. REPORT TYPE AND DATES COVERED   2011   3. NUMBER OF PART   2. SECURITY CLASSIFICATION   2. SECURITY CLASSIFICATION   3. REPORT TYPE AND DATES COVERED   3. ADDITION OF PAGES   3. REPORT TYPE AND DATES COVERED   3. REPORT TYPE AND DATES COVERED   3. REPORT TYPE AND DATES COVERED   3. PERFORMING DROAMZATION CROMMERS   3. REPORT TYPE AND DATES COVERED   3. PERFORMING ORGANIZATION NAME(S) AND ADDRESS(ES)   3. PERFORMING ORGANIZATION NAME(S) AND ADDRESS(ES)   3. PERFORMING ORGANIZATION REPORT NUMBER   3. REPORT NUMBE	Management and Budget, Paperwork Reduction Proje		A DEDORT TYPE AND	DATES COVED	ED
### AUTHOR AND SUBTRIE  Low-Level Sarin Neurotoxicity and its Modulation by Pyridostigmine  #### AUTHOR(S) Barry W. Wilson, Ph.D.  #### PERFORMING ORGANIZATION NAME(S) AND ADDRESS(ES) University of California Davis, California 95616  #### E-Mail: buwwilson@ucdavis.edu  #### SPONSORING/MONITORING AGENCY NAME(S) AND ADDRESS(ES) U.S. Army Medical Research and Materiel Command Fort Detrick, Maryland 21702-5012  ###################################	1. AGENCY USE ONLY (Leave	2. REPORT DATE			
Low-Level Sarin Neurotoxicity and its Modulation by Pyridostigmine  6. AUTHOR(S) Barry W. Wilson, Ph.D.  7. PERFORMING ORGANIZATION NAME(S) AND ADDRESS(ES) University of California Davis, California 95616  E-Mall: bwwllson@ucdavis.edu  9. SPONSORING/MONITORING AGENCY NAME(S) AND ADDRESS(ES) U.S. Army Medical Research and Materiel Command Fort Detrick, Maryland 21702-5012  11. SUPPLEMENTARY NOTES Report contains color  12. DISTRIBUTION/AVAILABILITY STATEMENT Approved for Public Release; Distribution Unlimited  12. DISTRIBUTION/AVAILABILITY STATEMENT Approved for Public Release; Distribution Unlimited  13. ABSTRACT (Maximum 200 Words)  The possibility that a combination of exposure to organophosphate esters (OPs) and the carbamate pyridostigmine bromide (PB) led to neurological symptoms (claimed to a low-grade organophosphate induced delayed neuropathy, OPIDN) in Sulf War veterans is under experimental study. Animals (hen, mouse) are treated with disoppropyl fluorophosphate (PDP) or sarin (GB) in the presence or absence of PB. We established subthreshold and threshold levels for the induction of OPIDN in hens repeatedly treated with TOCP or DFP. Preliminary findings suggest increased nerve damage when DFP-treated hens are concurrently treated with TPS. In the mouse, large single doses of TOCP failed to induce clinical or pathological signs of OPION.  14. SUBJECT TERMS Gulf War, Sarin, Pyridostigmine  15. NUMBER OF PAGES 32 16. PRICE CODE	•	October 2001	Annual (30 Sep		
Pyridostigmine  6. AUTHOR(S) Barry W. Wilson, Ph.D.  7. PERFORMING ORGANIZATION NAME(S) AND ADDRESS(ES) University of California Davis, California 95616  E-Mail: bwwilson@ucdavis.edu  9. SPONSORING/MONITORING AGENCY NAME(S) AND ADDRESS(ES) U.S. Army Medical Research and Materiel Command Fort Detrick, Maryland 21702-5012  11. SUPPLEMENTARY NOTES Report contains color  12a. DISTRIBUTION/AVAILABILITY STATEMENT Approved for Public Release; Distribution Unlimited  13. ABSTRACT (Maximum 200 Words)  The possibility that a combination of exposure to organophosphate esters (OPs) and the carbamate pyridostigmine bromide (PB) led to neurological symptoms (claimed to a low-grade organophosphate induced delayed neuropathy, OPIDN) in Gulf War veterans is under experimental study. Animals (hen, mouse) are treated with diisopropyl fluorophosphate (DFP) or sarin (CB) in the presence or absence of PB. We established subthreshold and threshold levels for the induction of OPIDN in hens repeatedly treated with TOCP or DFP. Preliminary findings suggest increased nerve damage when DFP-treated hens are concurrently treated with PB. In the mouse, large single doses of TOCP failed to induce clinical or pathological signs of OPIDN.  14. SUBJECT TERMS Gulf War, Sarin, Pyridostigmine  15. NUMBER OF PAGES 3.2 16. PRICE CODE					
6. AUTHOR(S) Barry W. Wilson, Ph.D.  7. PERFORMING ORGANIZATION NAME(S) AND ADDRESS(ES) University of California Davis, California 95616  E-Mail: bwwilson@ucdavis.edu  9. SPONSORING/MONITORING AGENCY NAME(S) AND ADDRESS(ES) U.S. Army Medical Research and Materiel Command Fort Detrick, Maryland 21702-5012  11. SUPPLEMENTARY NOTES Report contains color  122. DISTRIBUTION / AVAILABILITY STATEMENT Approved for Public Release; Distribution Unlimited  123. ABSTRACT (Maximum 200 Words)  The possibility that a combination of exposure to organophosphate esters (OPs) and the carbamate pyridostigmine bromide (PB) led to neurological symptoms (claimed to a low-grade organophosphate induced delayed neuropathy, OPIDN) in Gulf War veterans is under experimental study. Animals (hen, mouse) are treated with disopropyl fluorophosphate (DFF) or sarin (CB) in the presence or absence of PB. We established subthreshold and threshold levels for the induction of OPIDN in hens repeatedly treated with TOCP or DFP. Preliminary findings suggest increased nerve damage when DFP-treated hens are concurrently treated with PB. In the mouse, large single doses of TOCP failed to induce clinical or pathological signs of OPIDN.  14. SUBJECT TERMS Gulf War, Sarin, Pyridostigmine	Low-Level Sarin Neurotox	cicity and its Modulat	cion by	DAMD17-97.	-C-7057
Parry W. Wilson, Ph.D.  7. PERFORMING ORGANIZATION NAME(S) AND ADDRESS(ES)  Wilsonia 95616  E-Mail: bwwlison@ucdavis.edu  9. SPONSORING/MONITORING AGENCY NAME(S) AND ADDRESS(ES)  U.S. Army Medical Research and Materiel Command Fort Detrick, Maryland 21702-5012  11. SUPPLEMENTARY NOTES Report contains color  12a. DISTRIBUTION / AVAILABILITY STATEMENT Approved for Public Release; Distribution Unlimited  12b. DISTRIBUTION CODE  13. ABSTRACT (Maximum 200 Words)  The possibility that a combination of exposure to organophosphate esters (OPs) and the carbamate pyridostigmine bromide (PB) led to neurological symptoms (claimed to a low-grade organophosphate induced delayed neuropathy, OPIDN) in Gulf War veterans is under experimental study. Animals (hen, mouse) are treated with disopropyl fluorophosphate (DPP) or sarin (GB) in the presence or absence of PB. We established subthreshold and threshold levels for the induction of OPIDN in hens repeatedly treated with TOCP or DPP. Preliminary findings suggest increased nerve damage when DPP-treated hens are concurrently treated with PB. In the mouse, large single doses of TOCP failed to induce clinical or pathological signs of OPIDN.  14. SUBJECT TERMS Gulf War, Sarin, Pyridostigmine  15. NUMBER OF PAGES 32 16. PRICE CODE	Pyridostigmine				
Parry W. Wilson, Ph.D.  7. PERFORMING ORGANIZATION NAME(S) AND ADDRESS(ES)  Wilsonia 95616  E-Mail: bwwlison@ucdavis.edu  9. SPONSORING/MONITORING AGENCY NAME(S) AND ADDRESS(ES)  U.S. Army Medical Research and Materiel Command Fort Detrick, Maryland 21702-5012  11. SUPPLEMENTARY NOTES Report contains color  12a. DISTRIBUTION / AVAILABILITY STATEMENT Approved for Public Release; Distribution Unlimited  12b. DISTRIBUTION CODE  13. ABSTRACT (Maximum 200 Words)  The possibility that a combination of exposure to organophosphate esters (OPs) and the carbamate pyridostigmine bromide (PB) led to neurological symptoms (claimed to a low-grade organophosphate induced delayed neuropathy, OPIDN) in Gulf War veterans is under experimental study. Animals (hen, mouse) are treated with disopropyl fluorophosphate (DPP) or sarin (GB) in the presence or absence of PB. We established subthreshold and threshold levels for the induction of OPIDN in hens repeatedly treated with TOCP or DPP. Preliminary findings suggest increased nerve damage when DPP-treated hens are concurrently treated with PB. In the mouse, large single doses of TOCP failed to induce clinical or pathological signs of OPIDN.  14. SUBJECT TERMS Gulf War, Sarin, Pyridostigmine  15. NUMBER OF PAGES 32 16. PRICE CODE				, i	
Parry W. Wilson, Ph.D.  7. PERFORMING ORGANIZATION NAME(S) AND ADDRESS(ES)  Wilsonia 95616  E-Mail: bwwlison@ucdavis.edu  9. SPONSORING/MONITORING AGENCY NAME(S) AND ADDRESS(ES)  U.S. Army Medical Research and Materiel Command Fort Detrick, Maryland 21702-5012  11. SUPPLEMENTARY NOTES Report contains color  12a. DISTRIBUTION / AVAILABILITY STATEMENT Approved for Public Release; Distribution Unlimited  12b. DISTRIBUTION CODE  13. ABSTRACT (Maximum 200 Words)  The possibility that a combination of exposure to organophosphate esters (OPs) and the carbamate pyridostigmine bromide (PB) led to neurological symptoms (claimed to a low-grade organophosphate induced delayed neuropathy, OPIDN) in Gulf War veterans is under experimental study. Animals (hen, mouse) are treated with disopropyl fluorophosphate (DPP) or sarin (GB) in the presence or absence of PB. We established subthreshold and threshold levels for the induction of OPIDN in hens repeatedly treated with TOCP or DPP. Preliminary findings suggest increased nerve damage when DPP-treated hens are concurrently treated with PB. In the mouse, large single doses of TOCP failed to induce clinical or pathological signs of OPIDN.  14. SUBJECT TERMS Gulf War, Sarin, Pyridostigmine  15. NUMBER OF PAGES 32 16. PRICE CODE					
Parry W. Wilson, Ph.D.  7. PERFORMING ORGANIZATION NAME(S) AND ADDRESS(ES)  Wilsonia 95616  E-Mail: bwwlison@ucdavis.edu  9. SPONSORING/MONITORING AGENCY NAME(S) AND ADDRESS(ES)  U.S. Army Medical Research and Materiel Command Fort Detrick, Maryland 21702-5012  11. SUPPLEMENTARY NOTES Report contains color  12a. DISTRIBUTION / AVAILABILITY STATEMENT Approved for Public Release; Distribution Unlimited  12b. DISTRIBUTION CODE  13. ABSTRACT (Maximum 200 Words)  The possibility that a combination of exposure to organophosphate esters (OPs) and the carbamate pyridostigmine bromide (PB) led to neurological symptoms (claimed to a low-grade organophosphate induced delayed neuropathy, OPIDN) in Gulf War veterans is under experimental study. Animals (hen, mouse) are treated with disopropyl fluorophosphate (DPP) or sarin (GB) in the presence or absence of PB. We established subthreshold and threshold levels for the induction of OPIDN in hens repeatedly treated with TOCP or DPP. Preliminary findings suggest increased nerve damage when DPP-treated hens are concurrently treated with PB. In the mouse, large single doses of TOCP failed to induce clinical or pathological signs of OPIDN.  14. SUBJECT TERMS Gulf War, Sarin, Pyridostigmine  15. NUMBER OF PAGES 32 16. PRICE CODE	6. AUTHOR(S)				
7. PERFORMING ORGANIZATION NAME(S) AND ADDRESS(ES) University of California Davis, California 95616  E-Mall: buwllson@ucdavis.edu  9. SPONSORING/MONITORING AGENCY NAME(S) AND ADDRESS(ES) U.S. Army Medical Research and Materiel Command Fort Detrick, Maryland 21702-5012  11. SUPPLEMENTARY NOTES Report contains color  12a. DISTRIBUTION/AVAILABILITY STATEMENT Approved for Public Release; Distribution Unlimited  13. ABSTRACT (Maximum 200 Words)  The possibility that a combination of exposure to organophosphate esters (OPs) and the carbamate pyridostigmine bromide (PB) led to neurological symptoms (claimed to a low-grade organophosphate induced delayed neuropathy, OPIDN) in Gulf War veterans is under experimental study. Animals (hen, mouse) are treated with disopropyl fluorophosphate (DPF) or sarin (GB) in the presence or absence of PB. We established subthreshold and threshold levels for the induction of OPIDN in hens repeatedly treated with TOCP or DFP. Preliminary findings suggest increased nerve damage when DFP-treated hens are concurrently treated with PB. In the mouse, large single doses of TOCP failed to induce clinical or pathological signs of OPIDN.  14. SUBJECT TERMS Gulf War, Sarin, Pyridostigmine  15. NUMBER OF PAGES 32 16. PRICE CODE					
University of California Davis, California 95616  E-Mall: bwwllson@ucdavis.edu  9. SPONSORING/MONITORING AGENCY NAME(S) AND ADDRESS(ES)  U.S. Army Medical Research and Materiel Command Fort Detrick, Maryland 21702-5012  11. SUPPLEMENTARY NOTES Report contains color  12a. DISTRIBUTION/AVAILABILITY STATEMENT Approved for Public Release; Distribution Unlimited  12b. DISTRIBUTION CODE  13. ABSTRACT (Maximum 200 Words)  The possibility that a combination of exposure to organophosphate esters (OPs) and the carbamate pyridostigmine bromide (PB) led to neurological symptoms (claimed to a low-grade organophosphate induced delayed neuropathy, OPIDN) in Gulf War veterans is under experimental study. Animals (hen, mouse) are treated with disopropyl fluorophosphate (DFP) or sarin (GB) in the presence or absence of PB. We established subthreshold and threshold levels for the induction of OPIDN in hens repeatedly treated with TOCP or DFP. Preliminary findings suggest increased nerve damage when DFP-treated hens are concurrently treated with PB. In the mouse, large single doses of TOCP failed to induce clinical or pathological signs of OPIDN.  14. SUBJECT TERMS Gulf War, Sarin, Pyridostigmine  15. NUMBER OF PAGES 32 16. PRICE CODE	20223				1
University of California Davis, California 95616  E-Mall: bwwllson@ucdavis.edu  9. SPONSORING/MONITORING AGENCY NAME(S) AND ADDRESS(ES)  U.S. Army Medical Research and Materiel Command Fort Detrick, Maryland 21702-5012  11. SUPPLEMENTARY NOTES Report contains color  12a. DISTRIBUTION/AVAILABILITY STATEMENT Approved for Public Release; Distribution Unlimited  12b. DISTRIBUTION CODE  13. ABSTRACT (Maximum 200 Words)  The possibility that a combination of exposure to organophosphate esters (OPs) and the carbamate pyridostigmine bromide (PB) led to neurological symptoms (claimed to a low-grade organophosphate induced delayed neuropathy, OPIDN) in Gulf War veterans is under experimental study. Animals (hen, mouse) are treated with disopropyl fluorophosphate (DFP) or sarin (GB) in the presence or absence of PB. We established subthreshold and threshold levels for the induction of OPIDN in hens repeatedly treated with TOCP or DFP. Preliminary findings suggest increased nerve damage when DFP-treated hens are concurrently treated with PB. In the mouse, large single doses of TOCP failed to induce clinical or pathological signs of OPIDN.  14. SUBJECT TERMS Gulf War, Sarin, Pyridostigmine  15. NUMBER OF PAGES 32 16. PRICE CODE					
University of California Davis, California 95616  E-Mall: bwwllson@ucdavis.edu  9. SPONSORING/MONITORING AGENCY NAME(S) AND ADDRESS(ES)  U.S. Army Medical Research and Materiel Command Fort Detrick, Maryland 21702-5012  11. SUPPLEMENTARY NOTES Report contains color  12a. DISTRIBUTION/AVAILABILITY STATEMENT Approved for Public Release; Distribution Unlimited  12b. DISTRIBUTION CODE  13. ABSTRACT (Maximum 200 Words)  The possibility that a combination of exposure to organophosphate esters (OPs) and the carbamate pyridostigmine bromide (PB) led to neurological symptoms (claimed to a low-grade organophosphate induced delayed neuropathy, OPIDN) in Gulf War veterans is under experimental study. Animals (hen, mouse) are treated with disopropyl fluorophosphate (DFP) or sarin (GB) in the presence or absence of PB. We established subthreshold and threshold levels for the induction of OPIDN in hens repeatedly treated with TOCP or DFP. Preliminary findings suggest increased nerve damage when DFP-treated hens are concurrently treated with PB. In the mouse, large single doses of TOCP failed to induce clinical or pathological signs of OPIDN.  14. SUBJECT TERMS Gulf War, Sarin, Pyridostigmine  15. NUMBER OF PAGES 32 16. PRICE CODE					i
University of California Davis, California 95616  E-Mall: bwwllson@ucdavis.edu  9. SPONSORING/MONITORING AGENCY NAME(S) AND ADDRESS(ES)  U.S. Army Medical Research and Materiel Command Fort Detrick, Maryland 21702-5012  11. SUPPLEMENTARY NOTES Report contains color  12a. DISTRIBUTION/AVAILABILITY STATEMENT Approved for Public Release; Distribution Unlimited  12b. DISTRIBUTION CODE  13. ABSTRACT (Maximum 200 Words)  The possibility that a combination of exposure to organophosphate esters (OPs) and the carbamate pyridostigmine bromide (PB) led to neurological symptoms (claimed to a low-grade organophosphate induced delayed neuropathy, OPIDN) in Gulf War veterans is under experimental study. Animals (hen, mouse) are treated with disopropyl fluorophosphate (DFP) or sarin (GB) in the presence or absence of PB. We established subthreshold and threshold levels for the induction of OPIDN in hens repeatedly treated with TOCP or DFP. Preliminary findings suggest increased nerve damage when DFP-treated hens are concurrently treated with PB. In the mouse, large single doses of TOCP failed to induce clinical or pathological signs of OPIDN.  14. SUBJECT TERMS Gulf War, Sarin, Pyridostigmine  15. NUMBER OF PAGES 32 16. PRICE CODE	Z DEDECORANIC ODCANIZATION NA	ME(C) AND ADDDECC/EC)		9 DEDECIDADA	IC OPCANIZATION
Davis, California 95616  E-Mall: bwwllson@ucdavls.edu  9. SPONSORING/MONITORING AGENCY NAME(S) AND ADDRESS(ES)  11. SUPPLEMENTARY NOTES Report contains color  12. DISTRIBUTION / AVAILABILITY STATEMENT Approved for Public Release; Distribution Unlimited  13. ABSTRACT (Maximum 200 Words)  The possibility that a combination of exposure to organophosphate esters (OPs) and the carbamate pyridostigmine bromide (PB) led to neurological symptoms (claimed to a low-grade organophosphate induced delayed neuropathy, OPIDN) in Gulf War veterans is under experimental study. Animals (hen, mouse) are treated with diisopropyl fluorophosphate (DFP) or sarin (GB) in the presence or absence of PB. We established subthreshold and threshold levels for the induction of OPIDN in hens repeatedly treated with TOCP or DFP. Preliminary findings suggest increased nerve damage when DFP-treated hens are concurrently treated with PB. In the mouse, large single doses of TOCP failed to induce clinical or pathological signs of OPIDN.  14. SUBJECT TERMS Gulf War, Sarin, Pyridostigmine  15. NUMBER OF PAGES 32 16. PRICE CODE		ME(S) AND ADDRESS(ES)			
PMail: bwwiison@ucdavis.edu  9. SPONSORING/MONITORING AGENCY NAME(S) AND ADDRESS(ES)  U.S. Army Medical Research and Materiel Command Fort Detrick, Maryland 21702-5012  11. SUPPLEMENTARY NOTES Report contains color  12a. DISTRIBUTION / AVAILABILITY STATEMENT Approved for Public Release; Distribution Unlimited  12b. DISTRIBUTION CODE  The possibility that a combination of exposure to organophosphate esters (OPs) and the carbamate pyridostigmine bromide (PB) led to neurological symptoms (claimed to a low-grade organophosphate induced delayed neuropathy, OPIDN) in Gulf War veterans is under experimental study. Animals (hen, mouse) are treated with diisopropyl fluorophosphate (OFF) or sarin (GB) in the presence or absence of PB. We established subthreshold and threshold levels for the induction of OPIDN in hens repeatedly treated with TOCP or DFP. Preliminary findings suggest increased nerve damage when DFP-treated hens are concurrently treated with PB. In the mouse, large single doses of TOCP failed to induce clinical or pathological signs of OPIDN.  14. SUBJECT TERMS Gulf War, Sarin, Pyridostigmine  15. NUMBER OF PAGES 32 16. PRICE CODE				112. 011. 110	
9. SPONSORING/MONITORING AGENCY NAME(S) AND ADDRESS(ES)  U.S. Army Medical Research and Materiel Command Fort Detrick, Maryland 21702-5012  11. SUPPLEMENTARY NOTES Report contains color  12a. DISTRIBUTION / AVAILABILITY STATEMENT Approved for Public Release; Distribution Unlimited  13. ABSTRACT (Meximum 200 Words)  The possibility that a combination of exposure to organophosphate esters (OPs) and the carbamate pyridostigmine bromide (PB) led to neurological symptoms (claimed to a low-grade organophosphate induced delayed neuropathy, OPIDN) in Gulf War veterans is under experimental study. Animals (hen, mouse) are treated with discoproply fluorophosphate (OFF) or sarin (GB) in the presence or absence of PB. We established subthreshold and threshold levels for the induction of OPIDN in hens repeatedly treated with TOCP or DFP. Preliminary findings suggest increased nerve damage when DFP-treated hens are concurrently treated with PB. In the mouse, large single doses of TOCP failed to induce clinical or pathological signs of OPIDN.  14. SUBJECT TERMS Gulf War, Sarin, Pyridostigmine  15. NUMBER OF PAGES 32 16. PRICE CODE	Davis, California 95616				
9. SPONSORING/MONITORING AGENCY NAME(S) AND ADDRESS(ES)  U.S. Army Medical Research and Materiel Command Fort Detrick, Maryland 21702-5012  11. SUPPLEMENTARY NOTES Report contains color  12a. DISTRIBUTION / AVAILABILITY STATEMENT Approved for Public Release; Distribution Unlimited  13. ABSTRACT (Meximum 200 Words)  The possibility that a combination of exposure to organophosphate esters (OFS) and the carbamate pyridostigmine bromide (PB) led to neurological symptoms (claimed to a low-grade organophosphate induced delayed neuropathy, OPIDN) in Gulf War veterans is under experimental study. Animals (hen, mouse) are treated with discoproply fluorophosphate (DFF) or sarin (GB) in the presence or absence of PB. We established subthreshold and threshold levels for the induction of OPIDN in hens repeatedly treated with TOCP or DFP. Preliminary findings suggest increased nerve damage when DFP-treated hens are concurrently treated with PB. In the mouse, large single doses of TOCP failed to induce clinical or pathological signs of OPIDN.  14. SUBJECT TERMS Gulf War, Sarin, Pyridostigmine  15. NUMBER OF PAGES 32. 16. PRICE CODE					*
U.S. Army Medical Research and Materiel Command Fort Detrick, Maryland 21702-5012  11. SUPPLEMENTARY NOTES Report contains color  12a. DISTRIBUTION/AVAILABILITY STATEMENT Approved for Public Release; Distribution Unlimited  13. ABSTRACT (Maximum 200 Words)  The possibility that a combination of exposure to organophosphate esters (OPs) and the carbamate pyridostigmine bromide (PB) led to neurological symptoms (claimed to a low-grade organophosphate induced delayed neuropathy, OPIDN) in Gulf War veterans is under experimental study. Animals (hen, mouse) are treated with disporpyl fluorophosphate (DFP) or sarin (GB) in the presence or absence of PB. We established subthreshold and threshold levels for the induction of OPIDN in hens repeatedly treated with TOCP or DFP. Preliminary findings suggest increased nerve damage when DFP-treated hens are concurrently treated with PB. In the mouse, large single doses of TOCP failed to induce clinical or pathological signs of OPIDN.  14. SUBJECT TERMS Gulf War, Sarin, Pyridostigmine  15. NUMBER OF PAGES 32 16. PRICE CODE	E-Mail: bwwilson@ucdavis.edu				
U.S. Army Medical Research and Materiel Command Fort Detrick, Maryland 21702-5012  11. SUPPLEMENTARY NOTES Report contains color  12a. DISTRIBUTION/AVAILABILITY STATEMENT Approved for Public Release; Distribution Unlimited  13. ABSTRACT (Maximum 200 Words)  The possibility that a combination of exposure to organophosphate esters (OPs) and the carbamate pyridostigmine bromide (PB) led to neurological symptoms (claimed to a low-grade organophosphate induced delayed neuropathy, OPIDN) in Gulf War veterans is under experimental study. Animals (hen, mouse) are treated with disporpply fluorophosphate (DFP) or sarin (GB) in the presence or absence of PB. We established subthreshold and threshold levels for the induction of OPIDN in hens repeatedly treated with TOCP or DFP. Preliminary findings suggest increased nerve damage when DFP-treated hens are concurrently treated with PB. In the mouse, large single doses of TOCP failed to induce clinical or pathological signs of OPIDN.  14. SUBJECT TERMS Gulf War, Sarin, Pyridostigmine  15. NUMBER OF PAGES 32 16. PRICE CODE				0	
U.S. Army Medical Research and Materiel Command Fort Detrick, Maryland 21702-5012  11. SUPPLEMENTARY NOTES Report contains color  12a. DISTRIBUTION/AVAILABILITY STATEMENT Approved for Public Release; Distribution Unlimited  13. ABSTRACT (Maximum 200 Words)  The possibility that a combination of exposure to organophosphate esters (OPs) and the carbamate pyridostigmine bromide (PB) led to neurological symptoms (claimed to a low-grade organophosphate induced delayed neuropathy, OPIDN) in Gulf War veterans is under experimental study. Animals (hen, mouse) are treated with disporpply fluorophosphate (DFP) or sarin (GB) in the presence or absence of PB. We established subthreshold and threshold levels for the induction of OPIDN in hens repeatedly treated with TOCP or DFP. Preliminary findings suggest increased nerve damage when DFP-treated hens are concurrently treated with PB. In the mouse, large single doses of TOCP failed to induce clinical or pathological signs of OPIDN.  14. SUBJECT TERMS Gulf War, Sarin, Pyridostigmine  15. NUMBER OF PAGES 32 16. PRICE CODE					
U.S. Army Medical Research and Materiel Command Fort Detrick, Maryland 21702-5012  11. SUPPLEMENTARY NOTES Report contains color  12a. DISTRIBUTION/AVAILABILITY STATEMENT Approved for Public Release; Distribution Unlimited  13. ABSTRACT (Maximum 200 Words)  The possibility that a combination of exposure to organophosphate esters (OPs) and the carbamate pyridostigmine bromide (PB) led to neurological symptoms (claimed to a low-grade organophosphate induced delayed neuropathy, OPIDN) in Gulf War veterans is under experimental study. Animals (hen, mouse) are treated with disporpply fluorophosphate (DFP) or sarin (GB) in the presence or absence of PB. We established subthreshold and threshold levels for the induction of OPIDN in hens repeatedly treated with TOCP or DFP. Preliminary findings suggest increased nerve damage when DFP-treated hens are concurrently treated with PB. In the mouse, large single doses of TOCP failed to induce clinical or pathological signs of OPIDN.  14. SUBJECT TERMS Gulf War, Sarin, Pyridostigmine  15. NUMBER OF PAGES 32 16. PRICE CODE	9. SPONSORING / MONITORING AGE	NCY NAME(S) AND ADDRESS(E	S) .	10. SPONSORI	NG / MONITORING
Ti. SUPPLEMENTARY NOTES Report contains color  12a. DISTRIBUTION / AVAILABILITY STATEMENT Approved for Public Release; Distribution Unlimited  13. ABSTRACT (Maximum 200 Words)  The possibility that a combination of exposure to organophosphate esters (OPs) and the carbamate pyridostigmine bromide (PB) led to neurological symptoms (claimed to a low-grade organophosphate induced delayed neuropathy, OPIDN) in Gulf War veterans is under experimental study. Animals (hen, mouse) are treated with diisopropyl fluorophosphate (DFP) or sarin (GB) in the presence or absence of PB. We established subthreshold and threshold levels for the induction of OPIDN in hens repeatedly treated with TOCP or DFP. Preliminary findings suggest increased nerve damage when DFP-treated hens are concurrently treated with PB. In the mouse, large single doses of TOCP failed to induce clinical or pathological signs of OPIDN.  14. SUBJECT TERMS Gulf War, Sarin, Pyridostigmine  15. NUMBER OF PAGES 32. 16. PRICE CODE				AGENCY R	EPORT NUMBER
Ti. SUPPLEMENTARY NOTES Report contains color  12a. DISTRIBUTION / AVAILABILITY STATEMENT Approved for Public Release; Distribution Unlimited  13. ABSTRACT (Maximum 200 Words)  The possibility that a combination of exposure to organophosphate esters (OPs) and the carbamate pyridostigmine bromide (PB) led to neurological symptoms (claimed to a low-grade organophosphate induced delayed neuropathy, OPIDN) in Gulf War veterans is under experimental study. Animals (hen, mouse) are treated with diisopropyl fluorophosphate (DFP) or sarin (GB) in the presence or absence of PB. We established subthreshold and threshold levels for the induction of OPIDN in hens repeatedly treated with TOCP or DFP. Preliminary findings suggest increased nerve damage when DFP-treated hens are concurrently treated with PB. In the mouse, large single doses of TOCP failed to induce clinical or pathological signs of OPIDN.  14. SUBJECT TERMS Gulf War, Sarin, Pyridostigmine  15. NUMBER OF PAGES 32. 16. PRICE CODE	U.S. Army Medical Research and M	Materiel Command			
11. SUPPLEMENTARY NOTES Report contains color  12a. DISTRIBUTION/AVAILABILITY STATEMENT Approved for Public Release; Distribution Unlimited  13. ABSTRACT (Maximum 200 Words)  The possibility that a combination of exposure to organophosphate esters (OPs) and the carbamate pyridostigmine bromide (PB) led to neurological symptoms (claimed to a low-grade organophosphate induced delayed neuropathy, OPIDN) in Gulf War veterans is under experimental study. Animals (hen, mouse) are treated with diisopropyl fluorophosphate (DFP) or sarin (GB) in the presence or absence of PB. We established subthreshold and threshold levels for the induction of OPIDN in hens repeatedly treated with TOCP or DFP. Preliminary findings suggest increased nerve damage when DFP-treated hens are concurrently treated with PB. In the mouse, large single doses of TOCP failed to induce clinical or pathological signs of OPIDN.  14. SUBJECT TERMS Gulf War, Sarin, Pyridostigmine  15. NUMBER OF PAGES 32 16. PRICE CODE					
12a. DISTRIBUTION/AVAILABILITY STATEMENT Approved for Public Release; Distribution Unlimited  13. ABSTRACT (Maximum 200 Words)  The possibility that a combination of exposure to organophosphate esters (OPs) and the carbamate pyridostigmine bromide (PB) led to neurological symptoms (claimed to a low-grade organophosphate induced delayed neuropathy, OPIDN) in Gulf War veterans is under experimental study. Animals (hen, mouse) are treated with diisopropyl fluorophosphate (DFP) or sarin (GB) in the presence or absence of PB. We established subthreshold and threshold levels for the induction of OPIDN in hens repeatedly treated with TOCP or DFP. Preliminary findings suggest increased nerve damage when DFP-treated hens are concurrently treated with PB. In the mouse, large single doses of TOCP failed to induce clinical or pathological signs of OPIDN.  14. SUBJECT TERMS Gulf War, Sarin, Pyridostigmine  15. NUMBER OF PAGES 32 16. PRICE CODE	Tott Detrick, Wai yland 21702-301	L			
12a. DISTRIBUTION/AVAILABILITY STATEMENT Approved for Public Release; Distribution Unlimited  13. ABSTRACT (Maximum 200 Words)  The possibility that a combination of exposure to organophosphate esters (OPs) and the carbamate pyridostigmine bromide (PB) led to neurological symptoms (claimed to a low-grade organophosphate induced delayed neuropathy, OPIDN) in Gulf War veterans is under experimental study. Animals (hen, mouse) are treated with diisopropyl fluorophosphate (DFP) or sarin (GB) in the presence or absence of PB. We established subthreshold and threshold levels for the induction of OPIDN in hens repeatedly treated with TOCP or DFP. Preliminary findings suggest increased nerve damage when DFP-treated hens are concurrently treated with PB. In the mouse, large single doses of TOCP failed to induce clinical or pathological signs of OPIDN.  14. SUBJECT TERMS Gulf War, Sarin, Pyridostigmine  15. NUMBER OF PAGES 32 16. PRICE CODE					
12a. DISTRIBUTION/AVAILABILITY STATEMENT Approved for Public Release; Distribution Unlimited  13. ABSTRACT (Maximum 200 Words)  The possibility that a combination of exposure to organophosphate esters (OPs) and the carbamate pyridostigmine bromide (PB) led to neurological symptoms (claimed to a low-grade organophosphate induced delayed neuropathy, OPIDN) in Gulf War veterans is under experimental study. Animals (hen, mouse) are treated with diisopropyl fluorophosphate (DFP) or sarin (GB) in the presence or absence of PB. We established subthreshold and threshold levels for the induction of OPIDN in hens repeatedly treated with TOCP or DFP. Preliminary findings suggest increased nerve damage when DFP-treated hens are concurrently treated with PB. In the mouse, large single doses of TOCP failed to induce clinical or pathological signs of OPIDN.  14. SUBJECT TERMS Gulf War, Sarin, Pyridostigmine  15. NUMBER OF PAGES 32 16. PRICE CODE					
12a. DISTRIBUTION/AVAILABILITY STATEMENT Approved for Public Release; Distribution Unlimited  13. ABSTRACT (Maximum 200 Words)  The possibility that a combination of exposure to organophosphate esters (OPs) and the carbamate pyridostigmine bromide (PB) led to neurological symptoms (claimed to a low-grade organophosphate induced delayed neuropathy, OPIDN) in Gulf War veterans is under experimental study. Animals (hen, mouse) are treated with diisopropyl fluorophosphate (DFP) or sarin (GB) in the presence or absence of PB. We established subthreshold and threshold levels for the induction of OPIDN in hens repeatedly treated with TOCP or DFP. Preliminary findings suggest increased nerve damage when DFP-treated hens are concurrently treated with PB. In the mouse, large single doses of TOCP failed to induce clinical or pathological signs of OPIDN.  14. SUBJECT TERMS Gulf War, Sarin, Pyridostigmine  15. NUMBER OF PAGES 32 16. PRICE CODE				1	
12a. DISTRIBUTION / AVAILABILITY STATEMENT Approved for Public Release; Distribution Unlimited  13. ABSTRACT (Maximum 200 Words)  The possibility that a combination of exposure to organophosphate esters (OPs) and the carbamate pyridostigmine bromide (PB) led to neurological symptoms (claimed to a low-grade organophosphate induced delayed neuropathy, OPIDN) in Gulf War veterans is under experimental study. Animals (hen, mouse) are treated with diisopropyl fluorophosphate (OFP) or sarin (GB) in the presence or absence of PB. We established subthreshold and threshold levels for the induction of OPIDN in hens repeatedly treated with TOCP or DFP. Preliminary findings suggest increased nerve damage when DFP-treated hens are concurrently treated with PB. In the mouse, large single doses of TOCP failed to induce clinical or pathological signs of OPIDN.  14. SUBJECT TERMS Gulf War, Sarin, Pyridostigmine  15. NUMBER OF PAGES 32 16. PRICE CODE					
Approved for Public Release; Distribution Unlimited  13. ABSTRACT (Maximum 200 Words)  The possibility that a combination of exposure to organophosphate esters (OPs) and the carbamate pyridostigmine bromide (PB) led to neurological symptoms (claimed to a low-grade organophosphate induced delayed neuropathy, OPIDN) in Gulf War veterans is under experimental study. Animals (hen, mouse) are treated with diisopropyl fluorophosphate (OFP) or sarin (GB) in the presence or absence of PB. We established subthreshold and threshold levels for the induction of OPIDN in hens repeatedly treated with TOCP or DFP. Preliminary findings suggest increased nerve damage when DFP-treated hens are concurrently treated with PB. In the mouse, large single doses of TOCP failed to induce clinical or pathological signs of OPIDN.  14. SUBJECT TERMS  Gulf War, Sarin, Pyridostigmine  15. NUMBER OF PAGES 32 16. PRICE CODE	Report contains color		•		
Approved for Public Release; Distribution Unlimited  13. ABSTRACT (Maximum 200 Words)  The possibility that a combination of exposure to organophosphate esters (OPs) and the carbamate pyridostigmine bromide (PB) led to neurological symptoms (claimed to a low-grade organophosphate induced delayed neuropathy, OPIDN) in Gulf War veterans is under experimental study. Animals (hen, mouse) are treated with diisopropyl fluorophosphate (OFP) or sarin (GB) in the presence or absence of PB. We established subthreshold and threshold levels for the induction of OPIDN in hens repeatedly treated with TOCP or DFP. Preliminary findings suggest increased nerve damage when DFP-treated hens are concurrently treated with PB. In the mouse, large single doses of TOCP failed to induce clinical or pathological signs of OPIDN.  14. SUBJECT TERMS  Gulf War, Sarin, Pyridostigmine  15. NUMBER OF PAGES 32 16. PRICE CODE					
Approved for Public Release; Distribution Unlimited  13. ABSTRACT (Maximum 200 Words)  The possibility that a combination of exposure to organophosphate esters (OPs) and the carbamate pyridostigmine bromide (PB) led to neurological symptoms (claimed to a low-grade organophosphate induced delayed neuropathy, OPIDN) in Gulf War veterans is under experimental study. Animals (hen, mouse) are treated with diisopropyl fluorophosphate (OFP) or sarin (GB) in the presence or absence of PB. We established subthreshold and threshold levels for the induction of OPIDN in hens repeatedly treated with TOCP or DFP. Preliminary findings suggest increased nerve damage when DFP-treated hens are concurrently treated with PB. In the mouse, large single doses of TOCP failed to induce clinical or pathological signs of OPIDN.  14. SUBJECT TERMS  Gulf War, Sarin, Pyridostigmine  15. NUMBER OF PAGES 32 16. PRICE CODE					
The possibility that a combination of exposure to organophosphate esters (OPs) and the carbamate pyridostigmine bromide (PB) led to neurological symptoms (claimed to a low-grade organophosphate induced delayed neuropathy, OPIDN) in Gulf War veterans is under experimental study. Animals (hen, mouse) are treated with diisopropyl fluorophosphate (DFP) or sarin (GB) in the presence or absence of PB. We established subthreshold and threshold levels for the induction of OPIDN in hens repeatedly treated with TOCP or DFP. Preliminary findings suggest increased nerve damage when DFP-treated hens are concurrently treated with PB. In the mouse, large single doses of TOCP failed to induce clinical or pathological signs of OPIDN.  14. SUBJECT TERMS Gulf War, Sarin, Pyridostigmine  15. NUMBER OF PAGES 32 16. PRICE CODE					12b. DISTRIBUTION CODE
The possibility that a combination of exposure to organophosphate esters (OPs) and the carbamate pyridostigmine bromide (PB) led to neurological symptoms (claimed to a low-grade organophosphate induced delayed neuropathy, OPIDN) in Gulf War veterans is under experimental study. Animals (hen, mouse) are treated with diisopropyl fluorophosphate (DFP) or sarin (GB) in the presence or absence of PB. We established subthreshold and threshold levels for the induction of OPIDN in hens repeatedly treated with TOCP or DFP. Preliminary findings suggest increased nerve damage when DFP-treated hens are concurrently treated with PB. In the mouse, large single doses of TOCP failed to induce clinical or pathological signs of OPIDN.  14. SUBJECT TERMS Gulf War, Sarin, Pyridostigmine  15. NUMBER OF PAGES 32 16. PRICE CODE	Approved for Public Rele	ease; Distribution Un	limited		
The possibility that a combination of exposure to organophosphate esters (OPs) and the carbamate pyridostigmine bromide (PB) led to neurological symptoms (claimed to a low-grade organophosphate induced delayed neuropathy, OPIDN) in Gulf War veterans is under experimental study. Animals (hen, mouse) are treated with diisopropyl fluorophosphate (DFP) or sarin (GB) in the presence or absence of PB. We established subthreshold and threshold levels for the induction of OPIDN in hens repeatedly treated with TOCP or DFP. Preliminary findings suggest increased nerve damage when DFP-treated hens are concurrently treated with PB. In the mouse, large single doses of TOCP failed to induce clinical or pathological signs of OPIDN.  14. SUBJECT TERMS Gulf War, Sarin, Pyridostigmine  15. NUMBER OF PAGES 32 16. PRICE CODE					
The possibility that a combination of exposure to organophosphate esters (OPs) and the carbamate pyridostigmine bromide (PB) led to neurological symptoms (claimed to a low-grade organophosphate induced delayed neuropathy, OPIDN) in Gulf War veterans is under experimental study. Animals (hen, mouse) are treated with diisopropyl fluorophosphate (DFP) or sarin (GB) in the presence or absence of PB. We established subthreshold and threshold levels for the induction of OPIDN in hens repeatedly treated with TOCP or DFP. Preliminary findings suggest increased nerve damage when DFP-treated hens are concurrently treated with PB. In the mouse, large single doses of TOCP failed to induce clinical or pathological signs of OPIDN.  14. SUBJECT TERMS Gulf War, Sarin, Pyridostigmine  15. NUMBER OF PAGES 32 16. PRICE CODE					
The possibility that a combination of exposure to organophosphate esters (OPs) and the carbamate pyridostigmine bromide (PB) led to neurological symptoms (claimed to a low-grade organophosphate induced delayed neuropathy, OPIDN) in Gulf War veterans is under experimental study. Animals (hen, mouse) are treated with diisopropyl fluorophosphate (DFP) or sarin (GB) in the presence or absence of PB. We established subthreshold and threshold levels for the induction of OPIDN in hens repeatedly treated with TOCP or DFP. Preliminary findings suggest increased nerve damage when DFP-treated hens are concurrently treated with PB. In the mouse, large single doses of TOCP failed to induce clinical or pathological signs of OPIDN.  14. SUBJECT TERMS Gulf War, Sarin, Pyridostigmine  15. NUMBER OF PAGES 32 16. PRICE CODE					
The possibility that a combination of exposure to organophosphate esters (OPs) and the carbamate pyridostigmine bromide (PB) led to neurological symptoms (claimed to a low-grade organophosphate induced delayed neuropathy, OPIDN) in Gulf War veterans is under experimental study. Animals (hen, mouse) are treated with diisopropyl fluorophosphate (DFP) or sarin (GB) in the presence or absence of PB. We established subthreshold and threshold levels for the induction of OPIDN in hens repeatedly treated with TOCP or DFP. Preliminary findings suggest increased nerve damage when DFP-treated hens are concurrently treated with PB. In the mouse, large single doses of TOCP failed to induce clinical or pathological signs of OPIDN.  14. SUBJECT TERMS Gulf War, Sarin, Pyridostigmine  15. NUMBER OF PAGES 32 16. PRICE CODE	40 ADOTDAOT (Marries and Occ Marries				<u> </u>
carbamate pyridostigmine bromide (PB) led to neurological symptoms (claimed to a low-grade organophosphate induced delayed neuropathy, OPIDN) in Gulf War veterans is under experimental study. Animals (hen, mouse) are treated with diisopropyl fluorophosphate (DFP) or sarin (GB) in the presence or absence of PB. We established subthreshold and threshold levels for the induction of OPIDN in hens repeatedly treated with TOCP or DFP. Preliminary findings suggest increased nerve damage when DFP-treated hens are concurrently treated with PB. In the mouse, large single doses of TOCP failed to induce clinical or pathological signs of OPIDN.  14. SUBJECT TERMS Gulf War, Sarin, Pyridostigmine  15. NUMBER OF PAGES 32 16. PRICE CODE	13. ABSTRACT (Maximum 200 Words	<i>;</i> )			
carbamate pyridostigmine bromide (PB) led to neurological symptoms (claimed to a low-grade organophosphate induced delayed neuropathy, OPIDN) in Gulf War veterans is under experimental study. Animals (hen, mouse) are treated with diisopropyl fluorophosphate (DFP) or sarin (GB) in the presence or absence of PB. We established subthreshold and threshold levels for the induction of OPIDN in hens repeatedly treated with TOCP or DFP. Preliminary findings suggest increased nerve damage when DFP-treated hens are concurrently treated with PB. In the mouse, large single doses of TOCP failed to induce clinical or pathological signs of OPIDN.  14. SUBJECT TERMS Gulf War, Sarin, Pyridostigmine  15. NUMBER OF PAGES 32 16. PRICE CODE					
carbamate pyridostigmine bromide (PB) led to neurological symptoms (claimed to a low-grade organophosphate induced delayed neuropathy, OPIDN) in Gulf War veterans is under experimental study. Animals (hen, mouse) are treated with diisopropyl fluorophosphate (DFP) or sarin (GB) in the presence or absence of PB. We established subthreshold and threshold levels for the induction of OPIDN in hens repeatedly treated with TOCP or DFP. Preliminary findings suggest increased nerve damage when DFP-treated hens are concurrently treated with PB. In the mouse, large single doses of TOCP failed to induce clinical or pathological signs of OPIDN.  14. SUBJECT TERMS Gulf War, Sarin, Pyridostigmine  15. NUMBER OF PAGES 32 16. PRICE CODE	The possibility that a	combination of exposu	re to organopho	sphate este	ers (OPs) and the
organophosphate induced delayed neuropathy, OPIDN) in Gulf War veterans is under experimental study. Animals (hen, mouse) are treated with diisopropyl fluorophosphate (DFP) or sarin (GB) in the presence or absence of PB. We established subthreshold and threshold levels for the induction of OPIDN in hens repeatedly treated with TOCP or DFP. Preliminary findings suggest increased nerve damage when DFP-treated hens are concurrently treated with PB. In the mouse, large single doses of TOCP failed to induce clinical or pathological signs of OPIDN.  14. SUBJECT TERMS Gulf War, Sarin, Pyridostigmine  15. NUMBER OF PAGES 32 16. PRICE CODE	carbamate puridosticmin	e bromide (PB) led to	neurological s	vmptoms (cl	aimed to a low-grade
experimental study. Animals (hen, mouse) are treated with diisopropyl fluorophosphate (DFP) or sarin (GB) in the presence or absence of PB. We established subthreshold and threshold levels for the induction of OPIDN in hens repeatedly treated with TOCP or DFP. Preliminary findings suggest increased nerve damage when DFP-treated hens are concurrently treated with PB. In the mouse, large single doses of TOCP failed to induce clinical or pathological signs of OPIDN.  14. SUBJECT TERMS Gulf War, Sarin, Pyridostigmine  15. NUMBER OF PAGES 32 16. PRICE CODE	Carbamate pyridostrymin	dolayed nouronathy	OPIDN) in Gulf I	War veterar	s is under
(DFP) or sarin (GB) in the presence or absence of PB. We established subthreshold and threshold levels for the induction of OPIDN in hens repeatedly treated with TOCP or DFP. Preliminary findings suggest increased nerve damage when DFP-treated hens are concurrently treated with PB. In the mouse, large single doses of TOCP failed to induce clinical or pathological signs of OPIDN.  14. SUBJECT TERMS  Gulf War, Sarin, Pyridostigmine  15. NUMBER OF PAGES  32  16. PRICE CODE	organophosphace induced	delayed neuropathy,	treated with d	iicopropul	fluorophosphate
threshold levels for the induction of OPIDN in hens repeatedly treated with TOCP or DFP.  Preliminary findings suggest increased nerve damage when DFP-treated hens are concurrently treated with PB. In the mouse, large single doses of TOCP failed to induce clinical or pathological signs of OPIDN.  14. SUBJECT TERMS  Gulf War, Sarin, Pyridostigmine  15. NUMBER OF PAGES  32  16. PRICE CODE	experimental study. Ani	mais (nen, mouse) are	treated with d	rrsobrobar	subthroughold and
Preliminary findings suggest increased nerve damage when DFP-treated hens are concurrently treated with PB. In the mouse, large single doses of TOCP failed to induce clinical or pathological signs of OPIDN.  14. SUBJECT TERMS Gulf War, Sarin, Pyridostigmine  15. NUMBER OF PAGES 32 16. PRICE CODE	(DFP) or sarin (GB) in	the presence or absen	ce of PB. we es	stabilshed	Subthreshold and
treated with PB. In the mouse, large single doses of TOCP failed to induce clinical or pathological signs of OPIDN.  14. SUBJECT TERMS Gulf War, Sarin, Pyridostigmine  15. NUMBER OF PAGES 32 16. PRICE CODE	threshold levels for th	e induction of OPIDN	in hens repeated	dry treated	with TOCP or DEP.
treated with PB. In the mouse, large single doses of TOCP failed to induce clinical or pathological signs of OPIDN.  14. SUBJECT TERMS Gulf War, Sarin, Pyridostigmine  15. NUMBER OF PAGES 32 16. PRICE CODE	Preliminary findings su	ggest increased nerve	damage when DF	P-treated h	nens are concurrently
pathological signs of OPIDN.  14. SUBJECT TERMS Gulf War, Sarin, Pyridostigmine  15. NUMBER OF PAGES 32 16. PRICE CODE	treated with PB. In th	e mouse, large single	doses of TOCP	failed to i	Induce clinical or
14. SUBJECT TERMS Gulf War, Sarin, Pyridostigmine  15. NUMBER OF PAGES 32 16. PRICE CODE	pathological signs of O	PIDN.			
Gulf War, Sarin, Pyridostigmine  32  16. PRICE CODE					
Gulf War, Sarin, Pyridostigmine  32  16. PRICE CODE					
Gulf War, Sarin, Pyridostigmine  32  16. PRICE CODE					İ
Gulf War, Sarin, Pyridostigmine  32  16. PRICE CODE					
Gulf War, Sarin, Pyridostigmine  32  16. PRICE CODE					
Gulf War, Sarin, Pyridostigmine  32  16. PRICE CODE					
Gulf War, Sarin, Pyridostigmine  32  16. PRICE CODE			W		45 NUMBER OF BACES
16. PRICE CODE				1	
	Gulf War, Sarin, Pyrido:	stigmine		ļ.	
17. SECURITY CLASSIFICATION   18. SECURITY CLASSIFICATION   19. SECURITY CLASSIFICATION   20. LIMITATION OF ABSTRACT				1	16. PRICE CODE
	17. SECURITY CLASSIFICATION 1	18. SECURITY CLASSIFICATION	19. SECURITY CLASSI	FICATION	20. LIMITATION OF ABSTRACT

**OF ABSTRACT** 

Unclassified

OF THIS PAGE

Unclassified

Unclassified

OF REPORT

Unlimited

# **Table of Contents**

Cover	i
SF 298	ii
Introduction	
Body	
Materials	
Methods	
Task One.	
Task Two.	
Task Three	e
Task Four.	
Key Research Accompli	shments
Reportable Outcomes	
Conclusions	
References	
Appendices	8
Table 1. Tissues S	Sampled for Morphological Assessment10
Table 2. Morpholo	gical Assessment of Mice Treated with TOCP11
Table 3. Morpholo	gical Assessment of TOCP-Treated Mice12
Table 4. Morpholo	gical Assessment of Hens Treated with TOCP13
	gical Assessment of Hens Treated with Multiple Sarin15
Table 6. Morpholo	gical Assessment of Hens Treated with DFP +/- PB16
Graph 1. ChE Inhi	bition in Hens Treated with DFP +/- PB <b>19</b>
	Morphological Scores of Nerve Damage in Hens with DFP +/- PB20
Figure 1. Distal Su	ural Nerves Taken from Mice Treated with TOCP22
Figure 2. Medulla	Oblongata Taken from Hens Treated with TOCP24
Figure 3. Distal Pe	eroneal Taken from a Hen with PB26
Figure 4. Proxima	Sural Nerves Taken from Hens Treated with

### INTRODUCTION

It has been proposed that organophosphates (OPs) and carbamates may have acted together in triggering low-grade neurological syndromes in a small cohort of Gulf War veterans (Jamal et al., 1996; Haley and Kurt, 1997). There have been suggestions, for example, that prophylactic use of pyridostigmine bromide (PB) may have increased susceptibility to OP compounds (pesticides, nerve agents) present in the S.W. Asia theater of operations (Abou-Donia et al., 1996). Some allied troops may have been exposed to low airborne concentrations of sarin in Coalitionoccupied Iraq, and there is concern that such agents may be used offensively in future military and civilian conflicts. Recent experience with civilian exposures to sarin in Japan (Yokoyama et al., 1998) have challenged the widely held belief that sarin is unable to trigger the peripheral neuropathy that follows OP-induced actions on neuropathy target esterase (NTE). High doses of sarin (30-60 times the LD<sub>50</sub>) are known to bring about organophosphate induced delayed neuropathy (OPIDN) in the chicken (Davies et al., 1960; Gordon et al., 1983). Additionally, the low-grade neurological syndromes reported in Gulf War veterans have been interpreted as mild forms of OPIDN (Haley and Kurt, 1997). This is a central and peripheral nervous system (CNS-PNS) distal axonopathy that is readily induced in hens treated with disopropyl fluorophosphate (DFP) or tri-ortho-cresylphosphate (TOCP). TOCP has not been reported to induce the experimental myopathy associated with sarin, PB and other inhibitors of acetylcholinesterase (AChE; Dettbarn, 1984).

A goal of this research is to examine the hypothesis that PB may promote sarin's ability to induce muscle damage and axonal degeneration. The study is directed toward the following specific questions: (1) Will single and repeated low-level exposures to sarin and PB produce neurological and neuromuscular damage, respectively, in selected laboratory species chosen for their demonstrated sensitivity to OPIDN (hen) and ACh-induced myopathy (rodent)? (2) Even though motor endplates are vulnerable to damage after acute cholinesterase (ChE) inhibition and consequent excessive ACh receptor stimulation, will sensory nerve twigs and endings be more vulnerable than equivalent parts of motor fibers at the commencement of OPIDN? (3) Will PB exacerbate sub-clinical, sarin-induced CNS-PNS axonopathy when the carbamate is administered after the OP?

# **BODY**

#### Materials

Strain Cd1 male mice were purchased from Charles River. White leghorn hens were purchased from Lakeview Farms as day-old chicks and raised in Animal Science Department facilities at UC Davis. Dilute sarin (XGB) was supplied by the US Army Medical Research Institute of Chemical Defense. Diisopropyl fluorophosphate (DFP), paraoxon (PO), atropine sulfate, and 2-pralidoxime (2-PAM) were purchased from Sigma Chemical Co. Tri-ortho-cresyl phosphate (TOCP) was purchased from Acros Organics.

#### Methods

## Animal Injections

Chickens were dosed by intramuscular (im) injection in the pectoral muscle. Chickens that received TOCP were dosed by subcutaneous (sc) injection at the inner thigh. Birds dosed with high levels of OP compounds were given 20 or 50 mg/kg atropine sulfate prior to the OP injection to prevent acute cholinergic effects. If necessary, 2-pralidoxime (2-PAM; 50 mg/kg) was administered intravenously (iv) to further alleviate acute effects (Wilson, *et al.*, 1988).

Mice were dosed by sc injection at the back of the neck. Atropine (1-2 mg/kg) and 2-PAM were administered as necessary to alleviate acute cholinergic effects of high OP doses. One of our objectives was to prevent convulsions and the consequent lack of oxygen in the brain and damage that might confound the histopathology.

#### Sacrifice

Mice and chickens were sacrificed by cervical dislocation for biochemical assessments. Animals were anesthetized and perfused with buffered fixative through the ascending aorta (as described below) for morphological assessments.

# Tissue Sampling for Biochemistry

Chicken blood was drawn into heparinized syringes from the brachial (wing) or leg veins. The blood was centrifuged for 10 min at 1000 x g. The supernatant plasma was removed for ChE analysis (bird erythrocytes contain no cholinesterases). Brain and muscle were dissected after sacrifice. Tissues were kept on ice for immediate analysis, or frozen at -70°C for future study.

#### **ChE Determinations**

Samples were measured using the colorimetric method of Ellman, et al. (1961), modified for use with an automatic microplate reader.

# **Neuropathy Target Esterase Determinations**

Brain neuropathy target esterase (NTE) activity was determined by the colorimetric method of Johnson (1977) as modified by Wilson's laboratory (Mackay, *et al.*, 1996) from that of Correll and Ehrich (1991).

## **Protein Determinations**

Protein was measured by the method of Lowry (1951).

# **OPIDN Clinical Assessment**

Chickens were observed in their cages for standing and walking behavior. Observations were also made while prompting stationary birds to move by approaching or reaching towards them. Birds were characterized as being in one of five clinical states. 1: normal. 2: loss of coordination; stumbles; rests on hocks, but is able to stand. 3: leg weakness; bird rests and moves on its hocks; is unable to stand. 4: paralysis; legs are held out straight; bird can move by backpedaling; locomotion limited. 5: moribund; bird falls to its side; can't keep its body upright; bird can't move about.

#### Morphological and Semi-quantitative Analyses

Animals were anesthetized, heparinized, the chest and heart opened, and perfused through the ascending aorta with 4% paraformaldehyde in 0.1M sodium phosphate buffer (pH 7.4) for 10 sec followed by 5% glutaraldehyde in the same buffer for 10 min. Perfused animals were sent from the University of California at Davis (UC Davis) to Oregon Health & Science University (OHSU) for further processing. Selected tissues were dissected (Table 1). Tissues were placed in 0.1M sodium phosphate (pH 7.4), postfixed with 2% osmium tetroxide in the same buffer, dehydrated in ascending concentrations of ethanol, and embedded in Spurr's epoxy resin. One-micrometer-thick sections were stained with 1% toluidine blue and examined by bright-field microscopy. Thin sections were prepared as needed from sensory and motor nerve terminals, treated with 2% uranyl acetate and 1% lead citrate, and examined with a JEOL 100CX transmission electron microscope. Semi-quantitative light-microscopic assessment of neuropathological changes was made by two independent observers working without knowledge of the treatment schedule. Observed changes were scored as follows: 0 = normal no observable pathology; 1 = normal

appearance or non-specific changes (technically-induced); 2 = scattered abnormal cells (1-4 per low-magnification field); 3 = moderate numbers (5-8) of abnormal cells per low-magnification field, mostly early pathology observed; 4 = abnormal cells common and advanced pathology observed; 5 = advanced alterations, cellular destruction and cell loss. The assessment focused on the distal regions of peripheral nerves because reproducible changes can be detected there early in the disease process. The other tissue samples prepared in blocks are available if further assessment is required.

Animal dosing, perfusion, biochemistry and toxicology were carried out at the Institute of Toxicology and Environmental Health (ITEH) and the Department of Animal Science, located at UC Davis under the direction of P.I. Barry Wilson. Morphological assessment of sample tissues was carried out under subcontract at the Center for Research on Occupational and Environmental Toxicology (CROET), located at OHSU under the direction of co-P.I. Peter Spencer.

**Task One:** This consisted of "scoping" trials to establish appropriate dose/response ranges for sarin and control chemicals (DFP, TOCP and paraoxon).

## TOCP Dosing in Mice: Trial I

As reported previously, tissues were inadvertently frozen during their shipment from University of California Davis to Oregon Health and Science University, Portland. Frozen tissues are not usable for morphological examination.

# TOCP Dosing in Mice: Trial II

The mouse trial was repeated using higher levels of TOCP since no clinical signs of OPIDN were observed in the first trial (as reported in the 2000 annual report). Pairs of male Cd1 mice were given a single s.c. injection at the base of the neck of 0, 800, 1600, or 3200 mg/kg TOCP in corn oil vehicle. One animal treated with 3200 mg/kg was found dead one week after treatment, apparently killed by the other mouse treated at the same level. The mice were observed for 25 days after treatment, and no limb weakness was found. Animals were perfused and shipped to OHSU in an inner container surrounded by foam packing material; they were received in good condition. Seven animals were received for processing. From each animal the indicated tissues (see Table I) were processed into Spurr's epoxy plastic for examination by light and, if needed, by electron microscopy. Focus was placed on vulnerable distal regions of the tibial, peroneal and sural nerves, all of which in all animals were within normal limits (Table 2).

# **TOCP Mouse Trial III**

Pairs of mice received a single s.c. injection at the base of the neck of 0, 3.2 g/kg (the highest dose in the previous trial), or 6.4 g/kg undiluted TOCP. The agent leaked from the injection site in one high-dose animal. A higher dose was planned but not used as it appeared a single dose with a larger volume of TOCP could not be administered to the mice.

Animals were observed for 49 days for signs of OPIDN. No clinical signs were seen. Six mice were perfused and sent to OHSU for histological assessment. Hindlimb nerves were sectioned, mounted, stained, and scored. Focus was placed on vulnerable distal regions of the tibial, peroneal and sural nerves, all of which in all animals were within normal limits (Figure 1). One animal treated with 6.4g/kg TOCP showed minor abnormalities in the medial peroneal and distal tibial nerve (Table 3).

Taken together, the three TOCP Mouse Trials established that single doses of TOCP fail to induce OPIDN in the strain of the species examined.

### TOCP Dosing Trial in Chickens II

These trials sought to determine a threshold dose for TOCP-OPIDN for use in experiments seeking interactive (synergistic) effects of TOCP + PB in relation to OPIDN. The previous trial determined that a single s.c. dose (base of leg) of 50 mg/kg TOCP resulted in slight clinical signs of OPIDN (stage 1/2 by 23 days), while 100 mg/kg TOCP induced moderate signs (stage 3 by day 21-26). An intermediate dose was judged suitable for this work. Birds therefore received a single s.c. dose (base of leg) of 0 mg/kg (n = 1), 50 mg/kg )n = 2), 75 mg/kg (n = 3), or 100 mg/kg (n = 2) undiluted TOCP. Animals were observed for clinical signs of OPIDN for up to 28 days. No clinical signs were observed in animals treated with 0, 50 (n = 2) or 75 mg/kg (n = 1) TOCP. The remaining 75 mg/kg and 100 mg/kg birds all showed stage 2 signs at 19-20 days, and stage 3 by 27-28 days. One of the 75 mg/kg birds progressed to stage 3 at day 21 and advanced to a stage intermediate of 3 and 4 at the end of observation period.

Hens were perfused and sent to OHSU for histological assessment. Vulnerable regions of the peripheral and central nervous system were sectioned, mounted, stained, and scored (Table 4). Relative to controls, animals treated with 75 or 100 mg/kg TOCP which displayed clinical signs of OPIDN, showed pathological changes in peripheral nerves (distal regions > proximal regions), spinal cord and medulla oblongata (Figure 2). The pattern and distribution of neuropathology matched that expected for OPIDN.

**Task Two:** To determine thresholds and relative dose-effect levels for biochemical and morphological end-points using multiple sarin exposures. This will be the basis to estimate the "highest no-effect dosage" (HNED) of sarin.

#### And

**Task Three:** Similar to Task Two, but the goal is to estimate the "highest no-effect dosage" (HNED) of PB.

## Multiple Dosing Trial in Chickens

The purpose of this trial was to assess the effect of multiple doses and levels of XGB (sarin) or PB on ChE levels and clinical status. DFP was chosen as the positive OPIDN control because of prior experience in using multiple low dosages of this agent to induce OPIDN (TOCP is an effective control only when single doses of agents are assessed).

Hens were dosed 20 times (5 days/week for 4 weeks) via i.m. injection in the pectoral muscle. Animals were treated in pairs with the following agents administered daily: atropine control (see below); 100  $\mu$ g/kg DFP (positive OPIDN control); 25, 50 or 100  $\mu$ g/kg XGB; 100, 250 or 500  $\mu$ g/kg PB. The XGB treated birds received 20 mg/kg atropine 15-30 minutes prior to the sarin treatment. The atropine dose was raised to 50 mg/kg at the start of the second week. The atropine controls received the same dosage. The 100  $\mu$ g/kg XGB birds also received 50 mg/kg 2-PAM i.v. (leg vein) immediately after the XGB dose; one of the 25  $\mu$ g/kg XGB birds required 2-PAM on one occasion (at the start of the second week). The 2-PAM was given to birds that displayed marked acute toxic signs, including laying prone with the head down, often with eyes closed. One of the 100  $\mu$ g/kg XGB birds was found dead the morning following the first dose (though it showed only mild signs such as sitting 2 hours after treatment). The other 100  $\mu$ g/kg XGB bird died following the 5th dose. It had a mild convulsion while the 2-PAM was being administered.

Effects of dosing on body weight and plasma ChE levels were reported in the 2000 annual report. In summary, PB and atropine had minor effects on body weight. The XGB-treated birds had a

rapid weight loss of 15-25%, with recovery after dosing was stopped. The DFP controls showed a steady loss of weight over the first 37 days, even after dosing stopped. The DFP bird showing signs of OPIDN had lost close to 40% of its body weight by day 37. As expected, OP and carbamate treatment caused inhibition of plasma ChE. The atropine controls had no ChE inhibition, the 100  $\mu$ g/kg PB-treated birds were inhibited 50% of initial ChE activity, and the other PB, DFP and XGB treatments resulted in ChE inhibitions  $\geq$ 80%. ChE inhibition did not advance with repeated dosing.

Only one of the DFP positive controls showed clinical signs of OPIDN. It first showed stage 2 symptoms on day 23 (during the last week of dosing; it received the last 4 doses after showing signs). The OPIDN progressed to stage 3 on day 30, and to borderline stage 3/4 on 35. The bird remained at this stage until day 38, when it was perfused (along with one of the atropine controls) and shipped to OHSU for histological assessment. The remaining birds showed no clinical signs of OPIDN through day 50 (24 days after the last dose). These birds were perfused over days 50-52 and shipped to OHSU for histological assessment. From each of fourteen animals received, the following tissues (Table I) were sampled and are embedded in plastic. Samples were taken from a group of fourteen animals. The most distal nerves were sectioned, mounted, stained, and scored (Table 5).

Sampled nerves of animals treated with sarin or atropine were within normal limits. One of the six animals treated with PB (Hen #9,  $100 \mu g/kg$ ) had an atypical distal peroneal nerve but the tibial and sural nerves were within normal limits. Of the two animals treated with DFP, one was within normal limits and the other (Hen #16,  $100\mu g/kg$  DFP) showed pathology in all three distal nerves. In sum, there was a variable individual animal response to  $100 \mu g/kg$  DFP.

**Task Four:** Examine whether PB induces responses to sub-threshold doses of sarin or DFP when the carbamate is given before or after OP administration.

#### DFP/PB Multiple Dosing Trial

Groups of chickens (n = 3) were dosed with atropine (50 mg/kg; control group),  $100 \mu g/kg$  PB,  $100 \mu g/kg$  DFP,  $200 \mu g/kg$  DFP,  $100 \mu g/kg$  DFP + PB, or  $200 \mu g/kg$  DFP + PB. All birds received the stated dose of atropine, and PB treatment was given at the same time as the OP. Injections were given i.m. in the pectoral muscle; each agent was injected in a different area. Dosing was 5 days/week for up to 25 injections. Dosing ended when birds exhibited clinical signs of OPIDN.

Clinical signs of OPIDN were observed in the treatment groups as follows: no signs were seen in the atropine controls; no signs were seen in animals treated with 100  $\mu$ g/kg PB; birds in the 100  $\mu$ g/kg DFP group first exhibited stage 2 at day 22 and day 28, and the third bird progressed only to borderline stage 1/2 at day 34; the 200  $\mu$ g/kg DFP birds reached stage 2 at day 17/18 and 2 birds reached stage 3 at day 21/22 (then perfused); only 1 of the 100  $\mu$ g/kg DFP + PB birds reached stage 2, at day 37; the 200  $\mu$ g/kg DFP + PB birds reached stage 2 at day 14/16 and stage 3 at day 17/21.

DFP-treated birds showing signs of OPIDN (stage 2 or 3) were perfused, along with Atropine and PB controls. The 200  $\mu$ g/kg DFP birds were perfused at 21/22 days, and the 100  $\mu$ g/kg DFP birds were perfused at either 29 or 42 days. The perfused chickens were sent to OHSU for histological assessment (see Table 1). There is a general correlation between the OPIDN clinical

stage observed (1 = normal to 5 = moribund) and the level of histological damage (0/1 = normal to 5 = advanced alterations, cellular destruction and cell loss).

The plasma ChE was strongly inhibited in the DFP-dosed birds (with or without PB); by approximately 90% in birds receiving 100  $\mu$ g/kg DFP and 98% in birds dosed with 200  $\mu$ g/kg DFP (Graph 1). The ChE was depressed to this level after the initial dose and the depression level was maintained throughout the period of treatment. Plasma ChE of birds receiving PB alone was initially inhibited 30%, with inhibition increasing to ~70% with subsequent carbamate dosing.

Microscopical examination of sampled hind limb nerves of all animals treated with PB was within normal limits (Figure 3). DFP showed distal nerve fiber damage in the absence (Figure 4A, 4C) and presence (Figure 4B, 4D) of concurrent PB treatment. In the absence of PB treatment, one animal (#30) showed little change, a second (#31) showed distal nerve changes, and a third (#43) showed changes distally and proximally (Table 6). Animals treated with 200 μg/kg DFP showed distal and proximal neuropathologic changes. However, one animal (#32) showed sural and peroneal damage in the absence of pathology in the tibial nerve, while others (#'s 30 & 32) showed advanced pathology at all sampled sites.

Given that pathological changes were reliably detected in sural and peroneal nerves, it is possible to use these sites to compare nerve fiber damage between DFP- and DFP/PB-treated animals. Graph 2 provides data that are consistent with a dose response for DFP alone and an enhanced dose response for DFP/PB-treated animals. However, one animal in each of the two groups of three did not fit this pattern. Thus, it would be inappropriate to conclude the presence of a dose-response for both DFP and DFP/PB because of the very small numbers of animals (n=2 per group) that showed suggestions of this pattern.

# XGB/PB Multiple Dosing Trial

An experiment studying the effects of sarin in the presence and absence of PB is in progress. Groups of chickens (n = 3) are dosed with atropine (50 mg/kg; control group), 100  $\mu$ g/kg PB, 100  $\mu$ g/kg DFP, 100  $\mu$ g/kg DFP + PB, 100  $\mu$ g/kg XGB, or 100  $\mu$ g/kg XGB + PB. All birds receive atropine. Injections were given i.m. (pectoral muscle); each agent is injected in a different area. Dosing is 5 days/week for 6 weeks. Blood samples are being taken for plasma ChE measurements. At the end of the dosing period, the birds will be observed for 3 weeks for clinical signs of OPIDN, and then perfused and shipped to OHSU for histological assessment. Treatment of animals with DFP (OPIDN positive control) was stopped after they developed neurological signs.

#### KEY RESEARCH ACCOMPLISHMENTS

- Mice treated with single large doses of TOCP developed no clinical or pathological signs of OPIDN.
- ◆ A single dose of TOCP near the no-effect level for OPIDN induction was determined in hens. For the birds that exhibited clinical signs, the pattern and distribution of neuropathology match that expected for OPIDN.
- Multiple doses (20 over 4 weeks) of sarin did not induce clinical or neuropathological signs of OPIDN in hens.

◆ Concurrent treatment of hens with multiple doses of DFP + PB appeared to result in a greater degree of nerve damage than in animals treated with DFP alone. There was variability amongst birds; additional study is needed to confirm this result.

#### REPORTABLE OUTCOMES

Wilson BW, Henderson JD, Coatney EM, Nieberg PS and Spencer PS. 2001. Actions of pyridostigmine and organophosphate agents on chick cells, mice and chickens. Drug and Chemical Toxicology. In press.

Wilson BW, Henderson JD, Ramirez A, Kayton R and Spencer PS. 2001. Low level effects of pyridostigmine bromide and delayed neuropathy organophosphates in experimental animals. Proceedings of the Conference on Illnesses among Gulf War Veterans: A Decade of Scientific Research. Alexandria, Virginia. January 24-26, 2001.

Spencer PS, Henderson JD, Coatney EM, Nieberg PS and Wilson BW. 2001. Pyridostigmine and organophosphate agents actions on chick cells, mice and chickens. Presented at Society of Toxicology 40<sup>th</sup> Annual Meeting. San Francisco, California. March 25-29, 2001.

We thank reviewers of past reports for their comments and note the lack of research papers produced to date. The experiments are time-intensive, involving subchronic dosing of animals, the observation period for the delayed neuropathy, and the preparation and assessment of numerous histological specimens. These experiments are now coming to fruition.

### **CONCLUSIONS**

A low-level of TOCP in hens that induces OPIDN was determined. Mice treated with 85x this level of TOCP did not develop signs of OPIDN. Nevertheless, because others (Husain, *et al.*, 1993) have reported OP-induced nerve damage, multiple exposure experiments with TOCP, DFP, sarin and PB will be undertaken.

Multiple dose levels of DFP that induce OPIDN in hens were established. The effect of PB exposures alone and in conjunction with DFP was studied. Preliminary evidence has been obtained to suggest that repeated treatment with DFP + PB damages hen nerves to a greater degree than DFP alone.

An experiment with multiple exposures of GB in the presence or absence of PB is in progress. Included in this study are animals treated with DFP in the presence or absence of PB

# REFERENCES

Abou-Donia MB, Wilmarth KR, Jensen KF, Oehme FW, Kurt TL. 1996. Neurotoxicity resulting from coexposure to pyridostigmine bromide, deet, and permethrin: implications of Gulf War chemical exposures. J Toxicol Environ Health, 1996 May, 48(1):35-56.

Correll, L., and Ehrich, M. 1991. A microassay for neurotoxic esterase determinations. Fundam. Appl. Toxicol. 16:110-116.

Davies, D.R., Holland, P., Rumens, M.J. 1960. The relationship between the chemical structure and neurotoxicity of alkyl organophosphorus compounds. Br. J. Pharmacol. 15:271-278.

- Dettbarn, W.D. 1984. Pesticide induced muscle necrosis: mechanisms and prevention. Fundamental and Applied Toxicology 4(2Pt2):S18-26.
- Ellman GL, Courtney KD, Andres V Jr, Featherstone RM. 1961. A new and rapid colorimetric determination of acetylcholinesterase activity. Biochem. Pharm. 7:88-95.
- Friedman A; Kaufer D; Shemer J; Hendler I; Soreq H; Tur-Kaspa I. 1996. Pyridostigmine brain penetration under stress enhances neuronal excitability and induces early immediate transcriptional response. Nature Medicine 2(12):1382-5.
- Gordon, J.J., Inns, R.H., Johnson, M.K., Leadbeater, L., Maidment, M.P. Upshall, D.G., Cooper, G.H., Rickard, R.L. 1983. The delayed effects of nerve agents and some other organophosphorus compounds. Arch. Toxicol. 52:71-83.
- Haley R W and Kurt T L 1997. Self-reported exposure to neurotoxic chemical combinations in the gulf war. JAMA 277:231-237.
- Husain K, Vijayarahavan R, Pant SC, Raza SK, Pandey KS. 1993. Delayed neurotoxic effect of sarin in mice after repeated inhalation exposure. J. Appl. Toxicol. 13(2):143-145.
- Jamal GA, Hansen, S, Apartopoulos, F, Peden, A. 1996. Is there neurological dysfunction in "Gulf War syndrome?" J Neurol Neurosurg Psychiat. 60:449-451.
- Johnson, MK. 1977. Improved assay of neurotoxic esterase for screening organophosphates for delayed neuropathic potential. Arch. Toxicol. 37:113-115.
- Lotti M, Caroldi S, Capodicasa E and Moretto A. 1991. Promotion of organophosphate-induced delayed polyneuropathy by phenylmethanesulfonyl fluoride. Toxicol. Appl. Pharmacol. 108:234-241.
- Lowry, O. H., Rosebrough, N. J., Farr, A. L., and Randall, R. J. 1951. Protein measurements with the Folin phenol reagent. J. Biol. Chem. 193:265-275.
- Mackay, C.E., Hammock, B.D. and Wilson, B.W. 1996. Identification and isolation of a 155-kDa protein with neuropathy target esterase activity. Fundam. Appl. Toxicol. 30:23-30.
- Morita H, Yanagisawa N, Nakajima T, Shimizu M, Hirabayashi H, Okudera H, Nohara M, Midorikawa Y and Mimura S. 1995. Sarin poisoning on Matsumoto, Japan. The Lancet 346:290-293.
- Pastel, R.H. 1996. Medical Treatment of Sarin casualties. Translated incident report prepared by Biomedical R&D, Department of the Army
- Wilson BW, Henderson JD and Spencer PS. 1999. Relative inhibitions of mouse and chicken AChE and NTE by GB (sarin) and pyridostigmine. Conference on Federally Sponsored Gulf War Veteran's Illnesses Research. Pentagon City, June 23-25, 1999. Proceedings p. 161.
- Wilson BW, Henderson JD, Chow E, Schreider J, Goldman M, Culbertson R and Dacre JC 1988. Toxicity of an acute dose of agent VX and other organophosphorus esters in the chicken. J. Toxicol. Env. Health 23:103-113.
- Yokoyama K, Araki S, Murata K, Nishikitani M, Okumura T, Ishimatsu S, Takasu N. 1998. Chronic neurobehavioral and central and autonomic nervous system effects of Tokyo subway sarin poisoning. J Physiologie. 92(3-4):317-23.

#### APPENDICES

- Table 1. Tissues Sampled for Morphological Assessment
- Table 2. Morphological Assessment of Mice Treated with TOCP
- Table 3. Morphological Assessment of TOCP-Treated Mice
- Table 4. Morphological Assessment of Hens Treated with TOCP
- Table 5. Morphological Assessment of Hens Treated with Multiple Doses of Sarin
- Table 6. Morphological Assessment of Hens Treated with DFP +/- PB
- Graph 1. ChE Inhibition in Hens Treated with DFP +/- PB
- Graph 2. Average Morphological Scores of Nerve Damage in Hens Treated with DFP +/- PB

- Figure 1. Distal Sural Nerves Taken from Mice Treated with TOCP
- Figure 2. Medulla Oblongata Taken from Hens Treated with TOCP
- Figure 3. Distal Peroneal Taken from a Hen Treated with PB
- Figure 4. Proximal Sural Nerves Taken from Hens Treated with DFP +/- PB

**Table 1. Tissues Sampled for Morphological Assessment** 

Frontal Cortex	Soleus Muscle
Basal Ganglia	Sural Nerve Proximal
Hippocampus	Sciatic Nerve Distal
Cerebellar Vermis	Diaphragm Muscle
Medulla Oblongata	Interosseous Muscle
Spinal Cord Cervical	Lumbrical Muscle
Spinal Cord Thoracic	Tibial Nerve Mid
Spinal Cord Lumbar	Tibial Nerve Distal
Lumbar Dorsal Root Ganglia	Sciatic Nerve Mid
Sciatic Nerve Proximal	Sural Nerve Mid
Sciatic Nerve Mid-thigh	Tibial Nerve Proximal
Gastrocnemius	Tibial Nerve at Ankle
Sural Nerve Distal	Peroneal Nerve Proximal
Peroneal Nerve Mid	Peroneal Nerve Distal

Table 2. Morphological Assessment of Mice Treated with TOCP

Animal	TOCP Dose	Histological Score	Examined Tissue
CONTROL OF			Peroneal Nerve Distal
5A			Sciatic Nerve Distal
YA.	0 mg/kg	0	Sural Nerve Distal
por conference 11. Type			Tibial Nerve Distal
		0	Peroneal Nerve Distal
5B	0 mg/kg	1	Sural Nerve Distal
		2	Tibial Nerve Distal
			Peroneal Nerve Distal
6A 💛	0.8mg/kg		Sural Nerve Distal
			Tibial Nerve Distal
		1	Peroneal Nerve Distal
6B	0.8mg/kg	/kg 1 Sural Nerve Distal	Sural Nerve Distal
	•	0	Tibial Nerve Distal
		1 1 1 1 1 1 1	Peroneal Nerve Distal
7A	1.6 g/kg		Sural Nerve Distal
INNIUMNI S		1 1 1	Tibial Nerve Distal
		1	Peroneal Nerve Distal
7B	1.6 g/kg	1	Sural Nerve Distal
		1	Tibial Nerve Distal
	The second of the second		Peroneal Nerve Distal
8B	3.2 g/kg	J = 31.	Sural Nerve Distal
Superior (Contract)			Tibial Nerve Distal

Table 3. Morphological Assessment of TOCP-Treated Mice

Animal	TOCP Dose	Histological Score	Examined Tissue					
15	0 mg/kg	0	Sural Nerve Distal					
		1	Tibial Nerve Distal					
16	0 mg/kg	0	Peroneal Nerve Distal					
		0	Spinal Cord Cervial					
		1	Tibial Nerve Distal					
13	3.2 g/kg		Peroneal Nerve Distal					
The Control of the Co		0	Sural Nerve Distal					
		物 复数1备 摄	Tibial Nerve Distal					
14	3.2 g/kg	1	Peroneal Nerve Distal					
							0	Sural Nerve Distal
		0	Tibial Nerve Distal					
11	6.4 g/kg	2	Peroneal Nerve Medial					
а предвижения предвижения			Sural Nerve Distal					
		2	Tibial Nerve Distal					
12	6.4 g/kg	1	Peroneal Nerve Distal					
		1	Sural Nerve Distal					
		1	Tibial Nerve Distal					
		1	Medulla Oblongata					

Table 4. Morphological Assessment of Hens Treated with TOCP

Animal	TOCP Dose	OPIDN Sign at Perfusion	Histological Score	Examined Tissue		
	PART LESS		<b>52</b> 71 7 7	Peroneal Nerve Distal		
and the second			141	Peroneal Nerve Proximal		
	<b>W</b>		1	Sural Nerve Distal		
TOTAL SECTION	and the second		<u> </u>	Sural Nerve Proximal		
19	0 mg/kg	500000000 <b>1</b>	1	Tibial Nerve Distal		
Same and the Community of the Community				Tibial Nerve Proximal		
34 July 1997	AUGUS III		2	Spinal Cord Cervical		
45000	1447 R		11 11	Spinal Cord Lumbar		
I A TOTAL			4. 14. 1	Medulla Oblongata		
			1	Peroneal Nerve Distal		
22	50 mg/kg	1	1	Sural Nerve Distal		
			1	Tibial Nerve Distal		
	50 mg/kg 1	unique unique de la company	Peroneal Nerve Distal			
Material Community of the				Peroneal Nerve Proximal		
			2	Sural Nerve Distal		
25			1	Sural Nerve Proximal		
20		So mg/kg			unign Turkin inibia	Tibial Nerve Distal
5 S. C.			in the sec	Tibial Nerve Proximal		
All Control of the Co			1	Spinal Cord Cervical		
<b>187</b>			2	Medulla Oblongata		
			1	Peroneal Nerve Distal		
17	75 mg/kg	1	1	Sural Nerve Distal		
			0	Tibial Nerve Distal		
			3	Peroneal Nerve Distal		
			3	Peroneal Nerve Proximal		
simply as	S ( ) ( )		3	Sural Nerve Distal		
	MANAGA TI JUMAHA		3	Sural Nerve Proximal		
18	75 mg/kg	3/4	3	Tibial Nerve Distal		
,0	, o mg/kg		3	Tibial Nerve Proximal		
			3 3	Spinal Cord Cervical		
ir mariji			2	Spinal Cord Lumbar		
		allan	1 1	Sciatic Nerve Proximal		
	SPEAK TO THE PROPERTY OF THE P		2	Medulla Oblongata		

Table 4. Morphological Assessment of Hens Treated with TOCP (Cont.)

Animal	TOCP Dose	OPIDN Sign at Perfusion	Histological Score	Examined Tissue
			3	Peroneal Nerve Distal
			1	Peroneal Nerve Proximal
			2	Sural Nerve Distal
			4	Sural Nerve Proximal
20	75 ma/ka	3	2	Tibial Nerve Distal
20	75 mg/kg	3	3	Tibial Nerve Proximal
			2	Spinal Cord Cervical
			2	Spinal Cord Lumbar
			1	Sciatic Nerve Proximal
			2	Medulla Oblongata
	U Malabara A Santa br>A Santa		3	Peroneal Nerve Distal
	100 mg/kg	3	2	Peroneal Nerve Proximal
annual menter also			4	Sural Nerve Distal
iling a water (*)			3	Sural Nerve Proximal
23			2	Tibial Nerve Distal
20			4	Tibial Nerve Proximal
			2	Spinal Cord Cervical
2250000000		Yellows and the second		Spinal Cord Lumbar
e side ja si			11/2	Sciatic Nerve Proximal
			2	Medulla Oblongata
			3	Peroneal Nerve Distal
		1	1	Peroneal Nerve Proximal
			5	Sural Nerve Distal
	3		Sural Nerve Proximal	
24	100 mg/kg	3	2	Tibial Nerve Distal
27	100 mg/kg	J	3	Spinal Cord Cervical
			2	Spinal Cord Lumbar
			1	Sciatic Nerve Proximal
			3	Medulla Oblongata
			3	Tibial Nerve Proximal

Table 5. Morphological Assessment of Hens Treated with Multiple Doses of Sarin

Animal	Treatment	Score	Tissue
CLISCONOCHPRES		1	Peroneal Nerve Distal
1	Sarin 25 ug/kg		Sural Nerve Distal
		0 0	Tibial Nerve Distal
		1	Peroneal Nerve Distal
2	Sarin 25 ug/kg	1	Sural Nerve Distal
		1	Tibial Nerve Distal
and the second		0.0	Peroneal Nerve Distal
3	Sarin 50 ug/kg	1	Sural Nerve Distal
		1	Tibial Nerve Distal
		1	Peroneal Nerve Distal
4	Sarin 50 ug/kg	1	Sural Nerve Distal
		1.5	Tibial Nerve Distal
V-24		1	Peroneal Nerve Distal
7	Atropine 20 mg/kg	1	Sural Nerve Distal
		4 4 4	Tibial Nerve Distal
		1	Peroneal Nerve Distal
8	Atropine 20 mg/kg	1	Sural Nerve Distal
		1	Tibial Nerve Distal
	PB 0.1 mg/kg	5 %	Peroneal Nerve Distal
9			Sural Nerve Distal
		1.0	Tibial Nerve Distal
Winner Annual Zung gewessen	PB 0.1 mg/kg	1	Peroneal Nerve Distal
10		1	Sural Nerve Distal
		1	Tibial Nerve Distal
Marine Ma		1 1	Peroneal Nerve Distal
11	PB 0.25 mg/kg	1 1 1	Sural Nerve Distal
33985		1111	Tibial Nerve Distal
		1	Peroneal Nerve Distal
12	PB 0.25 mg/kg	1	Sural Nerve Distal
		1	Tibial Nerve Distal
		1	Peroneal Nerve Distal
13	PB 0.5 mg/kg	1	Sural Nerve Distal
		1	Tibial Nerve Distal
		1	Peroneal Nerve Distal
14	PB 0.5 mg/kg	1	Sural Nerve Distal
	0 0	1	Tibial Nerve Distal
192		4 5 7 6	Peroneal Nerve Distal
15	DFP 100 ug/kg	1	Sural Nerve Distal
			Tibial Nerve Distal
		2	Peroneal Nerve Distal
16	DFP 100 ug/kg	2	Sural Nerve Distal
	03	4	Tibial Nerve Distal

Table 6. Morphological Assessment of Hens Treated with DFP +/- PB

Animal	Dose Group	OPIDN Sign at Perfusion	Histological Score	Examined Tissue
	Dental Company of the Company		1	Peroneal Nerve Distal
200			1001	Peroneal Nerve Proximal
26	Atropine		2	Sural Nerve Distal
Ass			1	Tibial Nerve Distal
		( ) ( ) ( ) ( ) ( ) ( ) ( ) ( ) ( ) ( )	0	Peroneal Nerve Distal
	A 1		1	Sural Nerve Distal
27	Atropine	1	1	Tibial Nerve Distal
			1	Tibial Nerve Proximal
27.2			2	Peroneal Nerve Distal
20	manufig and analysis (Althrens of the con-		2 2 1 7 7	Peroneal Nerve Proximal
39	Atropine	1 1		Sural Nerve Distal
### ### ### ### ### ### ### ### ### ##			- 1 1 L	Tibial Nerve Distal
			1	Peroneal Nerve Distal
28	PB	1	1	Sural Nerve Distal
			1	Tibial Nerve Distal
4	HARRY		0	Peroneal Nerve Distal
000			1	Sural Nerve Distal
29	PB		1	Tibial Nerve Distal
40.47			1	Tibial Nerve Proximal
	PB 1	**************************************	1	Peroneal Nerve Distal
40			1	Sural Nerve Distal
42		1	1	Tibial Nerve Distal
			1	Tibial Nerve Proximal
			2	Peroneal Nerve Distal
			20 90 <b>1</b> 0 0	Peroneal Nerve Proximal
30	DFP (100)	2	1 1	Lumbar Dorsal Root Ganglia
100	and the second of the second o		-1	Sural Nerve Distal
			1	Tibial Nerve Distal
			2	Peroneal Nerve Distal
			1	Peroneal Nerve Proximal
			1	Lumbar Dorsal Root Ganglia
31	DFP (100)	1.5	2	Sural Nerve Distal
			1	Sural Nerve Proximal
			2	Tibial Nerve Distal
			1	Tibial Nerve Proximal
			2	Peroneal Nerve Distal
			2	Peroneal Nerve Proximal
43	DED (100)		2	Sural Nerve Distal
40	DFP (100)		2	Sural Nerve Proximal
444			2.5	Tibial Nerve Distal
garanta (			3	Tibial Nerve Proximal

Table 6. Morphological Assessment of Hens Treated with DFP +/- PB (Cont.)

Animal	Dose Group	OPIDN Sign at Perfusion	Histological Score	Examined Tissue
			2	Peroneal Nerve Distal
			1	Peroneal Nerve Proximal
00			1.5	Sural Nerve Distal
32	DFP (200)	2	4	Sural Nerve Proximal
			1	Tibial Nerve Distal
			2	Tibial Nerve Proximal
			1	Sciatic Nerve Proximal
			3	Peroneal Nerve Distal
			3	Peroneal Nerve Proximal
33	DFP (200)	3	2	Sural Nerve Distal
			2	Sural Nerve Proximal
			2.5	Tibial Nerve Distal
			4	Tibial Nerve Proximal
			2	Peroneal Nerve Distal
			2	Peroneal Nerve Proximal
44	DFP (200)	3	2	Sural Nerve Distal
	] 211 (200)	3	4	Sural Nerve Proximal
			2	Tibial Nerve Distal
			3	Tibial Nerve Proximal
			3	Peroneal Nerve Distal
			2	Peroneal Nerve Proximal
34	DFP (100)/PB		3	Sural Nerve Distal
		2.5	3	Sural Nerve Proximal
			2	Tibial Nerve Distal
			2	Tibial Nerve Proximal
			2	Peroneal Nerve Distal
		_	1.5	Peroneal Nerve Proximal
35	DFP (100)/PB	, -	2	Sural Nerve Distal
	511 (100)/1 B	1 0	1	Sural Nerve Proximal
			2	Tibial Nerve Distal
			1.5	Tibial Nerve Proximal
			- 1	Peroneal Nerve Distal
45	DFP (100)/PB		4	Sural Nerve Distal
2251				Tibial Nerve Distal
			. 2555 - 2555 - 2555 - 2555 - 2555 - 2555 - 2555 - 2555 - 2555 - 2555 - 2555 - 2555 - 2555 - 2555 - 2555 - 255	Peroneal Nerve Distal
- 1				Peroneal Nerve Proximal
36	DFP (200)/PB	, <b>–</b>		Sural Nerve Distal
- I	200//FB	3		Sural Nerve Proximal
		-		Tibial Nerve Distal
				Tibial Nerve Proximal

Table 6. Morphological Assessment of Hens Treated with DFP +/- PB (Cont.)

Animal	Dose Group	OPIDN Sign at Perfusion	Histological Score	Examined Tissue	
Section 1	A10		3	Peroneal Nerve Distal	
	A District of the Control of the Con		2	Peroneal Nerve Proximal	
38	DFP (200)/PB	3	2	Sural Nerve Distal	
30			4	Sural Nerve Proximal	
					3
			and the <b>4</b> constant	Tibial Nerve Proximal	
			1	Peroneal Nerve Distal	
46	46 DFP (200)/PB 3	3	2	Sural Nerve Distal	
			1	Tibial Nerve Distal	

PB dose is 100 ug/kg; DFP dose is number in parentheses, in ug/kg.



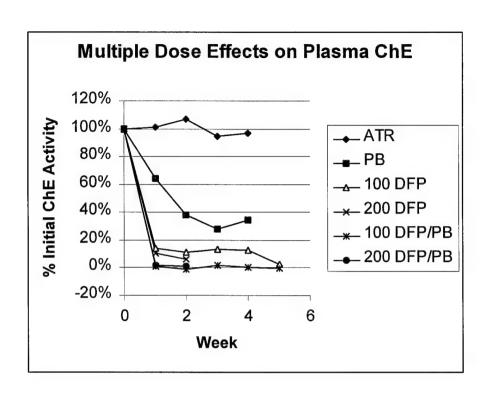

Graph 1. ChE Inhibition in Hens Treated with DFP +/- PB

Graph 2. Graphic representations of averaged scores for the proximal sural (A) and proximal peroneal (B) nerves.

- A. Demonstrates the semi quantitative trend for greater damage when DFP and PB are in combination. This trend is seen for both concentrations of DFP.
- B. This graph demonstrates the same trend for the proximal peroneal nerve.



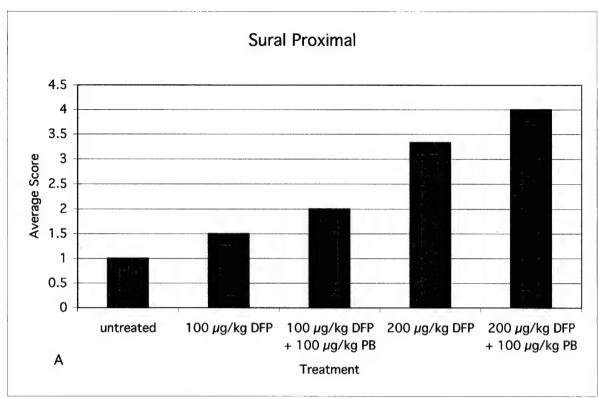

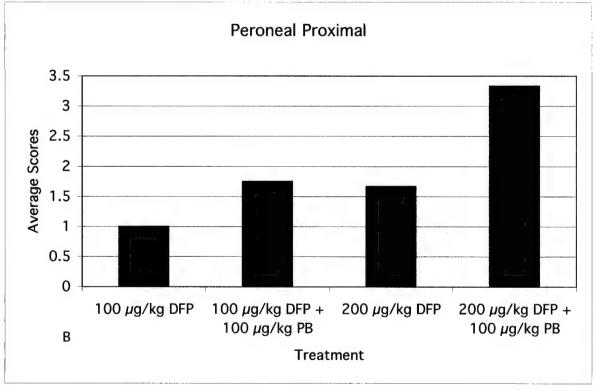

Figure 1. Cross sections of mouse distal sural nerves from the same level (ankle) of mice treated with TOCP. Mice were given single s.c. injections (base of neck). Animals were perfused 25 days after treatment. All of these nerves appear normal, with only preparation artifacts evident.

- A. Control mouse (#15) distal sural nerve (Bar =  $38 \mu m$ ).
- B. Distal sural nerve from a mouse (#13) dosed with 3.2 g/kg TOCP (Bar = 47  $\mu$ m).
- C. Distal sural nerve from mouse (#12) dosed with 6.4 g/kg TOCP (Bar = 38  $\mu$ m).



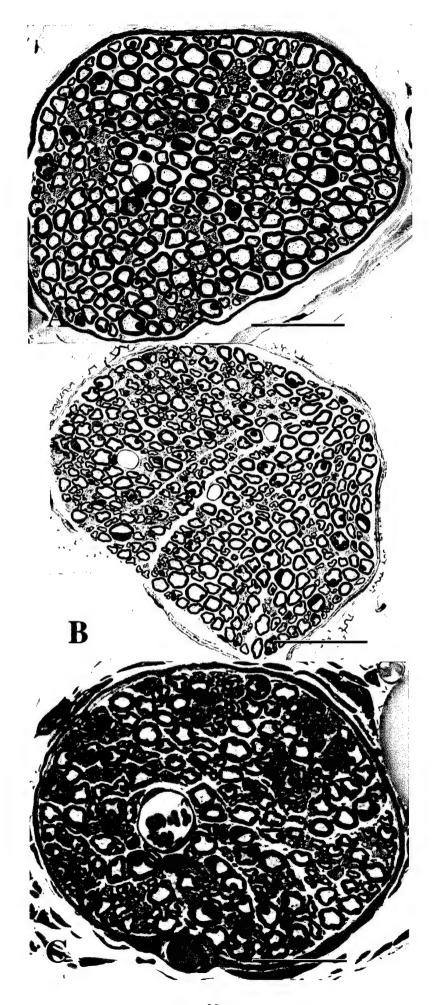

- Figure 2. Cross sections of hen medulla oblongata showing areas of myelinated nerve fibers in tracts corresponding to the distal ends of ascending spinal pathways. Hens were given a single s.c. injection (base of leg). Animals were perfused 27-28 days after treatment.
- A. #19 (control), showing normal morphology (stage 0-1) (bar =  $40 \mu m$ ).
- B. #18 (75 mg/kg TOCP) showing extensive myelinated nerve fiber degeneration (arrows). Arrows denote stages in axonal degeneration and asterisks are intact fibers (stage 2) (bar =  $44 \mu m$ ).
- C. #24 (100 mg/kg TOCP) showing similar stages of degeneration as B (arrows) (stage 3) (bar =  $56 \mu m$ ).
- D. #23 (100 mg/kg TOPC) demonstrating primary axonal degeneration (arrows) . Note myelinated nerve fibers that are normal in appearance (asterisks) (stage 2) (bar =  $20 \mu m$ ).

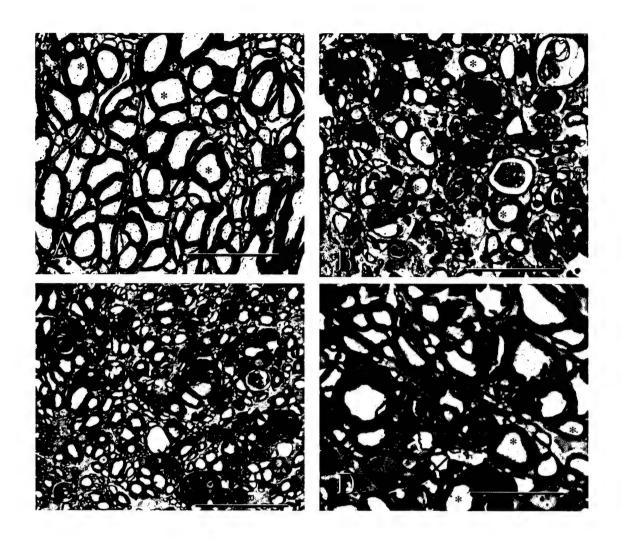

Figure 3. Cross section of the distal peroneal nerve of a hen (# 29) treated with 100  $\mu$ g/kg PB. The hen was given 21 i.m. injections (pectoral muscle) of 100  $\mu$ g/kg PB over a period of 29 days. The animal was perfused on the day after the last treatment. No pathology evident (Bar = 59  $\mu$ m).



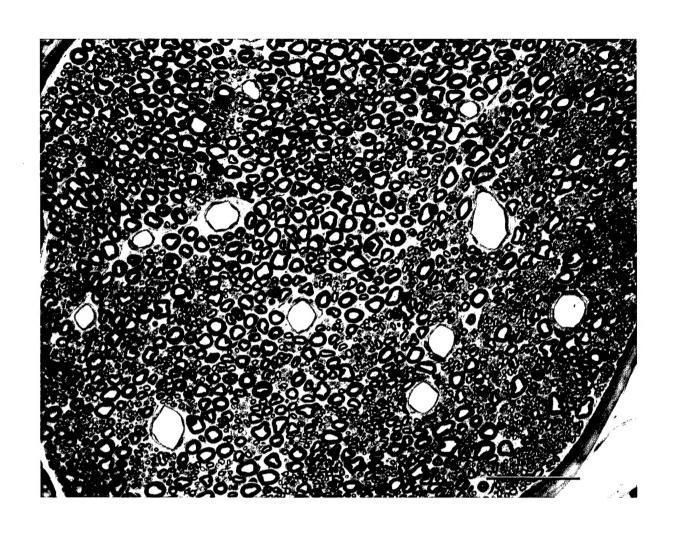

- Figure 4. Cross sections of the proximal (mid calf) sural nerves of hens treated with DFP.
- A. #43 dosed i.m (pectoral muscle) 20 times over 28 days with 100 mg/kg DFP. Hen was perfused 7 days after treatment ended. Nerve exhibits stage 2 pathology (Bar =  $62 \mu m$ ). Inset shows degenerating axons (arrows). Asterisks show preserved fibers (stage 2) (Bar =  $40 \mu m$ ).
- B. #34 dosed i.m. (pectoral muscle) 25 times over 35 days with 100 mg/kg DFP & 100 μg/kg PB. Hen was perfused 7 days after treatment ended (Bar = 60 μm). Inset shows degenerating myelinated nerve fibers (arrows). Note the myelinated nerve fibers that appear normal (asterisks) (Bar = 42 μm).
- C. #32 dosed i.m (pectoral muscle) 12 times over 16 days with 200 mg/kg DFP. Hen was perfused 6 days after treatment ended. Nerve exhibits stage 4 pathology (Bar =  $75 \mu m$ ). Inset shows degenerating myelinated nerve fibers (arrows). Note the number of myelinated nerve fibers that appear normal (asterisks) (Bar =  $42 \mu m$ ).
- D. #36 dosed i.m (pectoral muscle) 12 times over 16 days with 200 mg/kg DFP & 100 μg/kg PB. Hen was perfused 6 days after treatment ended. Nerve exhibits stage 4 pathology. Note axonal degeneration (Bar = 87 μm). Inset shows degenerating myelinated nerve fibers (arrows). Note the number of myelinated nerve fibers that appear normal (asterisks) (Bar = 29 μm).

